2022-07-18

Examining Associations Between Severity of Parental Depression and Anxiety Symptoms and Offspring Grey Matter

Kemp, Jennifer Victoria Anne

UNIVERSITY OF CALGARY

Examining Associations Between Severity of Parental Depression and Anxiety Symptoms and

Offspring Grey Matter

by

Jennifer Victoria Anne Kemp

A THESIS

SUBMITTED TO THE FACULTY OF GRADUATE STUDIES

IN PARTIAL FULFILMENT OF THE REQUIREMENTS FOR THE

DEGREE OF MASTER OF SCIENCE

GRADUATE PROGRAM IN NEUROSCIENCE

CALGARY, ALBERTA

JULY, 2022

Abstract

The aim of this thesis was to explore associations between severity of parental depression and anxiety symptoms, and offspring brain structure. Additionally, to see whether certain brain regions in offspring were uniquely associated to parental depression versus anxiety. One hundred and twenty-four adolescents aged 11-18 years (*M= 13.64, SD= 1.51*) were included in the final analysis. Each adolescent had to have at least one parent with a diagnosed mood disorder as per the Mini International Neuropsychiatric Interview (MINI). Adolescents themselves were to be free of any psychopathology at baseline as per the MINI-Kid. Parents filled out the Beck Depression Inventory (BDI-II) and the Generalized Anxiety Disorder Assessment (GAD-7) to assess current symptom severity and youths underwent magnetic resonance imaging on a 3 Tesla magnet to obtain brain structure data. Bivariate correlations revealed that higher parental depression scores were associated with greater cortical thickness in the left middle temporal gyrus, and that higher parental anxiety scores were associated with greater cortical thickness in the right middle temporal gyrus. After controlling for offspring age and intracranial volume (ICV), the left middle temporal gyrus remained significantly associated with parental depression and the right middle temporal gyrus was no longer significantly associated with parental anxiety. Higher parental anxiety scores were significantly associated with cortical thinning in the left inferior parietal region when controlling for offspring age and ICV. Greater cortical thickness in the left middle temporal gyrus was uniquely associated with higher parental depression scores, and reduced cortical thickness in the left inferior parietal region was uniquely associated with higher parental anxiety scores. These findings suggest that even within a group of high-risk adolescents, there may be elevated risk for altered grey matter volume and thickness depending on parent symptom severity.

Preface

This thesis is the independent work of the author J. V. A. Kemp. Portions of the introductory and discussion text are used with permission from Kemp et al (2022) of which I am the author. The experiments covered throughout were covered by the ethics certificate number REB17-2377, issued by the University of Calgary Conjoint Health Research Ethics Board (CHREB) for the study titled "Parenting brain and personality development and early adolescent risk for internalizing psychopathology" on March 21, 2018 – March 20, 2023.

Acknowledgements

I would first like to thank my supervisor Daniel, for taking me on as a graduate student, and for helping me grow immensely, both as a student and as a person in the last 2 years. He pushed me towards the publication of my first manuscript, and allowed me the freedom to explore different topics and work at my own pace. I have cultivated my writings skills and learned many new skills useful in clinical settings while working in his lab. Many thanks to my committee members Frank and Quentin, for lending me their ear, time, and expertise. I would also like to thank our lab coordinator Emily, RA's Hayley and Madison, and our many volunteers. If it wasn't for their steadfast dedication to our lab, I would have had no data to work with. I am sincerely grateful for Sneha Chenji, for mentoring me, answering any and all of my questions, taking a meeting with me at any time without any notice, and for taking the time to show me every single step of our imaging processing protocol.

I want to extend many thanks to my family. My parents, for supporting me with every decision, and encouraging me to pursue my academic dreams, no matter how far away from them it took me. I would not be where I am today without their work ethic and drive. The warmest of thank-you's goes to my fiancé Josh, who takes the brunt of my stress, and still somehow manages to encourage and support me through my academic journey. His patience, understanding and kind words are a supporting pillar of my work-life foundation.

Dedication

I would like to dedicate this thesis to my Grandma. I started this degree because of a passion for

mental health that she instilled into me. From engaging in spirited conversations about mental

health and pharmacotherapy, to sharing with me her experiences as a psychiatric nurse in the

'50s. Although I am finishing this degree without her here, I am so grateful to have had a

cheerleader as big as her to get me started. Thank you for the unwavering love, support, and care

packages it took to get me here. I aspire to be half the pioneering woman that you were in your

day.

Table of Contents

List of Tables

List of Figures

<center>**Introduction**</center>

Background

  Depressive and anxiety disorders are among the most common mental health disorders (Kessler et al., 2005; Liu et al., 2020), with both showing increases in incidence since the 1990s (James et al., 2018). Average age of onset for anxiety is 11 years, and before age 25 for depression (Kessler et al., 2005), but developing depression during adolescence is associated with a 30% increased risk for attempting suicide (Stringaris, 2017). Both disorders are associated with other health related problems such as suicidal ideation (Nguyen et al., 2013), insomnia (Johnson et al., 2006), and substance use (Mohamed et al., 2020). It is thus important to identify what renders individuals more vulnerable or resilient to depression and anxiety.

  Extant research indicates differences in subcortical grey matter volume and cortical thickness between individuals with versus without depressive (Nielsen et al., 2020; Schmaal et al.,2016; Shad et al., 2012) and anxiety disorders (Milham et al., 2005; Mueller et al., 2013; Wang et al., 2018). However, it is unclear whether these structural differences are a pre-existing risk factor, or if they are an outcome or concomitant of the disorder (Shapero et al., 2019). One well-established factor that places individuals at risk for developing depression or anxiety is a family history of these disorders (Weissman et al., 2016). As such, researchers have examined brain structure in never clinically depressed or anxious offspring of parents with a history of depression or anxiety, compared to those without a parental history of these disorders. Having a parent with a history of internalizing (i.e., depressive or anxiety) disorders has been linked to altered grey matter volumes in regions involved in cognitive-affective processes broadly, and mood and anxiety disorders specifically (e.g., amygdala, hippocampus, basal ganglia, prefrontal

<div align="right">9</div>

and temporoparietal regions), echoing similar findings of altered grey matter in people with versus without depression (e.g., Schmaal et al., 2016; Shad et al., 2012). While affective disorders tend to aggregate within families (Macoveanu et al., 2018; Nickson et al., 2016), many offspring of parents with depression or anxiety disorders do not develop the disorder themselves (Duffy et al., 2012; Hajek et al., 2013), therefore making it imperative to identify premorbid structural biomarkers of risk. Multiple studies have compared brain structure in adults and youth with versus without a parental history of depression (Foland-Ross et al., 2015; Gotlib et al., 2020; Pagliaccio et al., 2020; Peterson et al., 2009), however, no studies to our knowledge have examined whether the severity of parental depressive or anxiety psychopathology within youth with a family history of depression or anxiety is associated with alterations in adolescent brain structure. Understanding whether severity of parental psychopathology is associated with offspring brain structure may further our ability to identify those youth most at risk for depression and anxiety, even within groups of already high-risk adolescents.

Brain Structure Differences in Individuals with versus without Depression

Neuroimaging studies have noted structural differences in adults with versus without major depressive disorder, specifically cortical thinning in the orbitofrontal cortex (OFC) (Grieve et al., 2013; Nielsen et al., 2020; Zhao et al., 2017), the anterior cingulate cortex (ACC) and the posterior cingulate cortex (PCC) (Grieve et al., 2013; Schmaal et al., 2016). The ACC is implicated in goal-directed behaviour, emotional learning, and expressing internal states, and overactivity of this region can alter affective state and expression (Devinsky et al., 1995). The OFC is responsible for stimulus-reinforcement associations, and alterations to this region may impair an individual's ability to gauge when a behavioural response is no longer appropriate (Rolls, 2004). Other studies examining cortical regions in association with depression have

reported thicker grey matter in the fusiform gyrus (Zhao et al., 2017), the medial prefrontal

cortex (mPFC) (Schmaal et al., 2017), and the insula (Opel et al., 2019). The fusiform region is

implicated in processing of emotionally salient stimuli, specifically processing emotional faces

of others (Wang et al., 2018). Alterations to this region may affect one's ability to process the

emotions of others, which subsequently affects emotional regulation (Phan et al., 2002). The

insula works in concert with the ACC to express internal emotional states (Gasquoine, 2014).

The mPFC is responsible for regulating emotional states, and alterations to this region may

reflect uncontrollable shifts in mood reflected in depression and anxiety (Waugh et al., 2014).

Studies examining subcortical differences between people with versus without depression

have reported reduced grey matter volume in the putamen (Baumann et al., 1999), hippocampus

(Bremner et al., 2000; Roddy et al., 2019; Sheline et al., 1999; Zhao et al., 2017) and the

amygdala (Hastings et al., 2003; Sheline et al., 1998). The amygdala is a key component of the

limbic system, and is responsible for the processing of salient stimuli, regardless of valence, but

has been especially implicated in processing and responding to threatening stimuli (Phan et al.,

2002). The hippocampus is highly implicated in stress regulation and emotional response, and is

vulnerable to environmental stressors during development (Rao et al., 2010). Its key

responsibilities in affective processing include processing and responding to positive stimuli, and

encoding and retrieving emotional, autobiographical memories (Zhu et al., 2019). Alterations in

the amygdala or hippocampus may therefore be linked to altered processing of emotionally

salient stimuli in depression.

Adolescents with versus without depression similarly show changes in brain structure.

These include reduced global surface area and reduced cortical thickness in the mOFC (Schmaal

et al., 2017, Nielson et al., 2020), ACC, and insula (Schmaal et al., 2016), and lower grey matter

volume in the dorsal lateral prefrontal cortex (dlPFC), cerebellum (Shad et al., 2021), and hippocampus (Caetano et al., 2007).

Brain Structure Differences in Individuals with Versus without Anxiety

The literature also shows brain structure differences in individuals with versus without anxiety disorders. Some studies reported that adults with an anxiety disorder show greater grey matter in the dorsal medial prefrontal cortex (dmPFC), the dlPFC (Moon et al., 2014; Schienle et al., 2011), the amygdala (Machado-de-Sousa et al., 2014; Schienle et al., 2011), and the hippocampus (Machado-de-Sousa et al., 2014). The dlPFC is highly connected with the inferior frontal gyrus (iFG) as there exists a negative feedback mechanism between the two regions that regulates appraisals of the salience of emotional stimuli (Morawetz et al., 2016). The dlPFC also contributes to attention and executive functioning, which is often impaired in people with anxiety (Parnham & Buckingham, 2016). Compared to adolescents without generalized anxiety disorder (GAD), adolescents with GAD show greater grey matter in the vmPFC (Gold et al., 2017), superior temporal gyrus (De Bellis et al., 2002), insula (Mueller et al., 2013), and putamen (Liao et al., 2014). Furthermore, adolescents with anxiety disorders show reduced grey matter volume in the amygdala and hippocampus (Gold et al., 2017; Milham et al., 2005; Mueller et al., 2013).

Brain Structure Differences in Individuals with Versus Without a Family History of Depression or Anxiety

Various studies have examined depressive and anxiety symptoms dimensionally in association with the individual's brain structure (Auerbach et al., 2017; Grieve et al., 2013; Nielsen et al., 2020; Schienle et al., 2011). However, no studies, to our knowledge, have examined whether the severity of parental psychopathology within youth with a family history of depression or anxiety is associated with alterations in adolescent brain structure. That is, no

studies to our knowledge have assessed parental symptoms dimensionally, in association with offspring grey matter. It is well documented that anxiety and mood disorders tend to aggregate within families (Macoveanu et al., 2018; Nickson et al., 2016) and that individuals with a first degree relative, more specifically a parent or caregiver suffering from anxiety or depression, are several times more likely to develop an affective disorder themselves (Foland-Ross et al., 2016; Maciejewski et al., 2018; Weissman et al., 1987, 2016). For clarity, we refer to offspring of parents with depression or anxiety as "high-risk." For example, in their seminal work, Weissman et al., (1987) followed 182 offspring aged 6-23 years where at least one parent was depressed, or neither parent was depressed. They found that offspring of parents with depression showed significantly increased incidences of depression, phobias, social anxiety, and alcohol dependence over time. Similarly, Warner et al., (1999) used a multi-generational design to follow offspring of depressed parents until the offspring had their own children. They found that 49% of the third generation offspring who had both a parent and grandparent diagnosed with depression demonstrated elevated anxiety symptoms before pubertal onset (Warner et al., 1999). Additionally, having a parent or caregiver suffer from a mood disorder is associated with a decreased age of onset of affective disorders in offspring (Myrna et al., 1987; Weissman et al., 1997). These youth continued to be at elevated risk for depression up to 30 years later (Weissman et al., 2016).

We recently conducted a scoping review examining associations between parental mood and anxiety disorders and offspring brain structure and found a range of well-replicated structural brain differences in high-risk offspring compared to non-high-risk controls (Kemp et al., 2022). We included studies that used MRI to examine offspring brain structure in association with parental depression, anxiety, and bipolar disorder (BD), and searched for studies that

assessed parental symptoms dimensionally. Furthermore, we examined associations based on sample age ranges; children (age 2-12), adolescents (age 13-24 years), and adults (aged 25 and older).

We found 5 studies that examined the fusiform region in high-risk offspring, and majority of the studies showed that thinning of the fusiform was associated with parental depression (Foland-Ross et al., 2015, 2016; Ozalay et al., 2016; Papmeyer et al., 2015). The fusiform is implicated in perceiving emotional faces (Wang et al., 2018) and processing emotions in general (Zhang et al., 2012). Furthermore, alterations to the right fusiform have been associated with attention biases towards negative stimuli (Leung et al., 2009) and are implicated in the genetic risk for depression (Montag et al., 2009). As majority of the literature examining the fusiform in association with parental psychopathology has reported negative associations with parental psychopathology (Kemp et al., 2022), we therefore expect reduced fusiform thickness to be associated with higher parental depression scores in our sample of high-risk adolescents.

Our review also identified seven studies (Amico et al., 2011; Baaré et al., 2010; Chen et al., 2010; Durmusoglu et al., 2018; MacMaster et al., 2008; Mannie et al., 2014; Papmeyer et al., 2015) that examined the hippocampus in high-risk offspring, and the majority of those studies reported smaller hippocampal volume in association with parental depression. The hippocampus is highly implicated in emotional processing. In particular, the hippocampus is implicated in stress regulation and emotional response, and is vulnerable to environmental stressors during development (Rao et al., 2010). Its key responsibilities in affective processing include processing and responding to positive stimuli, and encoding and retrieving emotional, autobiographical memories (Zhu et al., 2019). As such, we expect to see a negative association between parental depressive and anxiety scores and offspring hippocampus volumes.

Similarly, we identified seven papers in our review that examined the amygdala in high-risk offspring, and majority reported smaller amygdala volumes in association with parental depression and anxiety (Chai et al., 2015; Lupien et al., 2011; Nickson et al., 2016; Saleh et al., 2012; Shapero et al., 2019). The amygdala is a key structure in the processing of emotional stimuli, specifically in evaluating the salience of emotional stimuli and determining whether a stimulus is threatening or not (Phan et al., 2002). As such, it is long known that alterations to the amygdala may lead to diminished emotional responses and behaviours (Bagshaw et al., 1965), which is supported by human and animal studies where parts of the amygdala are damaged or lesioned (Andrewes et al., 2019). We chose the amygdala as one of our regions of interest because its structural associations with depression and anxiety (Hastings et al., 2004), as well as parental depression (Boccardi et al., 2010; Chai et al., 2015; Nickson et al., 2016; Saleh et al., 2012) and anxiety (Donnici et al., 2021; Wen et al., 2017) are well replicated. We expect to see lesser amygdala grey matter volume in association with increased parental depression and anxiety in our sample of high-risk offspring.

Finally, we also identified five studies that examined temporo-parietal regions in high-risk offspring (Foland-Ross et al., 2015, 2016; Hao et al., 2017; Ozalay et al., 2016; Papmeyer et al., 2015; Talati et al., 2013); three of them reported thinning of the inferior parietal region in association with parental depression (Hao et al., 2017; Ozalay et al., 2016; Peterson et al., 2009). The inferior parietal region is a complex region that plays a part in the default mode network and in audiovisual integrational processing of emotions (Müller et al., 2013). Prior studies have suggested that people with depression fail to de-activate the inferior parietal region when processing audiovisual information, which leads to continued inhibition when trying to process positive audiovisual stimuli (Müller et al., 2014). As such, alterations to this region may impair

one's ability to perceive rewarding audiovisual stimuli. Various studies identified in our review also examined the temporal cortex in high-risk offspring (Foland-Ross et al., 2015, 2016; Hao et al., 2017; Ozalay et al., 2016; Papmeyer et al., 2015; Talati et al., 2013). Two studies reported significant associations between parental depression and offspring's middle temporal gyrus (Lebel et al., 2016; Ozalay et al., 2016), however the direction of effect was different in each study. Moreover, a recent study revealed positive associations between the middle temporal gyrus and adolescent anxiety (Wang et al., 2021), warranting examination of this region in association with parental depression and anxiety severity. The middle temporal gyrus is part of the default mode network as well, and connects with the iFG and prefrontal regions in order to aid semantic information retrieval and comprehension of events, relationships, and actions (Davey et al., 2016). As such, we expect to see positive associations between parental depression and anxiety scores and offspring's middle temporal gyrus thickness.

For illustrative purposes, we discuss some key studies examining associations between parental depression and offspring brain structure. Peterson et al. (2009) compared 54 adults and 12 children aged 6-54 with a family history of depression to 34 adults and 31 children with no such family history; the group with family history showed cortical thinning of the inferior and middle frontal gyri, the posterior temporal cortex, and the superior frontal gyrus. Their results were similar for both the children and adults. Baaré et al. (2010) compared 59 sets of twins in their mid 30s to late 40s with a family history of depression to 53 sets of age matched twins without any first degree relatives having history of any clinically significant psychopathology and compared their grey matter volume. Baaré et al. (2010) reported lesser hippocampal grey matter volume in the adults at high familial risk for depression compared to the low-risk group. Similarly, Amico et al. (2011) reported lesser right hippocampal and dlPFC grey matter when

comparing 30 high risk adults (30-32 years) to 64 adults without a family history of depression. Recently, Burhanoglu et al. (2021) compared a group of high-risk, never-depressed 22 year old's to an age matched, high-risk group with depression. The never-depressed high-risk group had significantly larger left amygdala volumes than the high-risk group with depression; the authors suggested that greater amygdala volume may serve as a resilience factor against depression in high-risk youth. Most of these studies recruited both high and low risk youth, but in some studies, a number of the adolescent participants had already experienced clinically significant symptoms of depression or anxiety (Chai et al., 2015; Pagliaccio et al., 2020). To our knowledge, Foland-Ross et al., (2015, 2016) and Burhanoglu et al. (2021) are the only studies to date whose high-risk adolescent sample had no history of clinically significant psychopathology, which points to a gap in the literature in establishing premorbid markers of risk for depression and anxiety. Our scoping review identified no studies that examined adult or adolescent offspring of parents with versus without only an anxiety disorder (Kemp et al., 2022), possibly due to the high comorbidity of anxiety and depressive symptoms (Aina & Susman, 2006).

Seven perinatal studies in parents with non-clinical levels of depressive and anxiety symptoms suggest links between severity of maternal depressive or anxiety symptoms assessed dimensionally and offspring brain structure. All seven of the studies used longitudinal designs, measuring maternal anxiety or depressive symptoms in the second or third trimester or the postnatal period. Of the four studies that examined the amygdala, two found that higher prenatal depressive symptoms (Wen et al., 2017) and postnatal anxiety symptoms (Donnici et al., 2021) were associated with larger amygdala volumes in offspring, whereas one study found no association between maternal depressive symptoms and offspring (age 10 years) amygdala volume (Zou et al., 2019). Another study found that higher prenatal depressive scores were

associated with smaller amygdala volumes in offspring (age 4 years) (Acosta et al., 2020). Three other studies examined associations between perinatal maternal depressive symptoms and offspring cortical thickness; two reported that higher depressive scores across various perinatal time points were associated with cortical thinning in the frontal and temporal lobe (Zou et al., 2019), as well as the right iFG (pars triangularis, pars opercularis, precentral and rostral middle frontal regions) and the middle and superior temporal region (inferior temporal and supramarginal regions) (Lebel et al., 2016). The third study reported that second trimester anxiety scores were significantly associated with reduced grey matter in the anterior, dorsolateral, ventrolateral and orbitofrontal prefrontal cortex, medial and lateral temporal lobe, post central gyrus, and middle occipital and fusiform gyri (Buss et al., 2010).

For the present study, we used an ROI-based approach rather than a whole brain analysis. Our recent review (Kemp et al., 2022) included 39 neuroimaging studies exploring associations between parental psychopathology and offspring brain structure, 30 of which were ROI-based. As such, Kemp et al. (2022) revealed that most studies report significant negative associations between parental psychopathology and offspring amygdala, hippocampus, fusiform, and inferior parietal region grey matter; and two studies found alterations in the middle temporal gyrus were associated with parental psychopathology, though the direction of effect differed. Additionally, whole brain analyses may have an increased likelihood of type I errors, and smaller sample sizes may be underpowered to correct for multiple comparisons.

Developmental Trajectories

It is important to consider the typical developmental trajectory of brain structure when examining its associations with parental mental health. Cortical thinning begins in early or mid-childhood and continues steadily through adulthood (Walhovd et al., 2017;Mills et al.,

2016), with a slight acceleration during adolescence (Tamnes et al., 2017). Peak grey matter density occurs first in the primary sensorimotor cortex and later in higher order areas (dlPFC, inferior parietal and superior temporal gyrus) (Giedd et al., 2010). Additionally, subcortical structures such as the caudate follow a similar trajectory as frontal lobes and reach peak grey matter density later on in adolescence (Giedd et al., 2010). Higher order regions mature temporally after the lower-order sensori-motor regions because the high order regions functionally integrate the lower order regions (Gogtay et al., 2004). Typically, thinning of grey matter begins in the dorsal parietal cortex, spreads rostrally over the frontal cortex and caudally and laterally over the parietal and occipital cortex, ending with the temporal cortex (Gogtay et al., 2004).

Prefrontal and parietal regions reach peak grey matter density much later compared to regions in the primary sensorimotor cortex, with typical peaks occuring around 10-11 years of age (Giedd et al., 2010) and they do not reach full maturity until the early to mid twenties (Geidd, 2004). This is beacause these regions follow cubic trajectories in which they initially increase in grey matter during childhood, followed by decreases in adolescence and then stabilization during adulthood (Shaw et al., 2008). As such, the cubic development of these cortical regions (Shaw et al., 2008) indicate that higher cortical grey matter denisty during childhood, lower cortical grey matter density during adolescence, and higher cortical grey matter density during adulthood in these regions may reflect risk for psychiatric disorders. Conversely, larger subcortical structures (amygdala and hippocampus) during the adolescent developmental window may represent abberant development (Lupien et al., 2011; Pechtel et al., 2014), whereas smaller subcortical structures earlier on in childhood may represent abberant development (Acosta et al., 2020). Both the amygdala and hippocampus are rich in glucocorticoid receptors,

rendering them vulnerable to the effects of stress during critical developmental periods (Dahmen et al., 2018). Stress may be most damaging to subcortical regions first between ages 3-5, then again around age 11-13, and to cortical regions around age 14-16 (Andersen et al., 2008a; Hanson et al., 2015). As such, the effects of stress exposure on brain maturation at during specific developmental periods may increase susceptibility to developing psychopathology in adolescence (Andersen et al., 2008b).

Cortical expansion occurs via neurogenesis and cortical column generation during the perinatal developmental period (Bhardwaj et al., 2006; Borrell et al., 2019), though less is known about these changes that occur throughout the lifespan. The brain remains plastic throughout the lifespan, and studies suggest that adult neurogenesis can take place in the hippocampus (Kempermann et al., 2018). Given that brain regions develop at different rates and have potentially different sensitive windows, parental psychopathology may have varying effects throughout childhood, adolescence, and early adulthood, and may have effects in opposite directions. As such, we controlled for offspring age and sex when examining associations between parental psychopathology and offspring brain structure.

Aims and Hypotheses

While there are well-established brain structure differences in offspring with versus without a parental history of depression, and associations of parental perinatal anxiety and depressive symptoms with offspring brain structure (Kemp et al., 2022), it remains unclear whether adolescent offspring cortical thickness and subcortical volume is associated with severity of parental psychopathology within a sample of youth whose parents have a history of depressive or anxiety disorders. The current study examined brain regions whose volume or thickness differentiate those with versus without depression or anxiety and that differentiate

individuals with versus without a family history of these disorders. As such, the current study examined the inferior parietal region, the middle temporal gyrus, the fusiform, hippocampus, and amygdala. We hypothesize that higher parental depression and anxiety symptoms will be associated with smaller subcortical volumes and reduced grey matter in the inferior parietal region and greater grey matter in the middle temporal gyrus. Furthermore, we hypothesize that depressive and anxiety symptom scores will show unique associations with offspring brain structure.

Methods

Participants and procedure

Participants were recruited from the general population through online and paper advertisements posted around the community that targeted parents with a current or lifetime history of depression or anxiety. The final analyses contained 124 parent/child dyad participants. Youth were 11-18 years of age (*M= 13.64, SD= 1.51*) and 62% female, (*n = 84*) (Table 1.). Parents were 92% female (*n=124*) and 76% of the sample were of Caucasian decent (*n=103*)(Table 1.). The median household income was $75,000-$100,000 and 68% of parents in the study had completed some university or college training (Table 1). Youth had no history of clinically significant mood or anxiety disorders at baseline, and the parent met diagnostic criteria for either current or lifetime history of a mood or anxiety disorder (Table 2). Parental depression severity ranged from minimal (48%) and mild (25.2%), to moderate (14%) and severe (12.8%), as per the cut-off scores outlined in the Beck Depression Inventory-II Manual (Beck et al., 1996). Power analysis with an alpha of .05 indicated that a study sample size of 124 had 80% power to detect medium effect size in correlations (*r= 0.24*) between parent depression and anxiety symptoms and offspring brain structure.

Table 1.

Participant Demographic Information

Sex	Parents (%)	Youths (%)
Male	8.1	38
Female	91.9	62
Ethnicity	Parents (%)	Youths (%)
Aboriginal/Metis	3.7	3.0
Arabic	2.2	2.2
Asian	3.7	5.2
East Indian	0.7	n/a
Filipino	1.5	0.7
Hispanic	5.2	2.2
Indian	0.7	n/a
Melado	0.7	n/a
Mixed Heritage	1.4	17.8
Nepali	.7	n/a
Sikh	.7	n/a
South Asian	.7	n/a
White/Caucasian	76.3	66.7

Household Income	%
Under $25,000	4.4
$25,000-$49,000	17.0
$50,000-$74,999	10.4
$75,000-$99,000	18.5
$100,000-$124,999	15.6
$125,000-$149,999	8.1
$150,000-$174,999	7.4
Over $175,000	14.8
Not disclosed	3.7

Parent Education Level	%
Some High School	4.5
High School Diploma	4.4
Trades	17.0
College/University	54.9
Postgraduate	18.6
Other	0.7

Table 2.

Parental Depressive Diagnostic Status

Parent Diagnostic Status		
	Current (%)	Past (%)
Major Depressive Disorder	26.7	73.3
Generalized Anxiety Disorder	17.0	11.9

*Parental anxiety diagnostic status does not add up to 100 because not every parent met diagnostic criteria for anxiety

Participants from this study were a part of a broader study to assess adolescent premorbid risk and resiliency factors for the development of clinical depressive and anxiety episodes. A parental history of major depression, persistent depressive disorder, bipolar disorder, or generalized or social anxiety disorder was assessed via the Mini International Neuropsychiatric Interview (MINI) (Sheehan et al., 1998), and the absence of a history of these disorders in youth was confirmed via the MINI-KID (Sheehan et al., 2010). The breakdown of parent mental disorders was 76% major depressive disorder (n= 103), 20% PDD (n=27), 15.5% bipolar disorder (n=21), 27.4% social anxiety (n=37), and 26.6% generalized anxiety disorder (GAD) (n=36) (Percentages do not add to 100 given many parents had multiple diagnoses). Inclusion criteria required that the child did not have braces or other contradictions to MRI scans.

Youth completed MRI scans and parents completed the Beck Depression Inventory-II (BDI-II) (Beck et al., 1996) and the Generalized Anxiety Disorder-7 (Spitzer et al., 2006) as respective measures of depressive and anxiety symptom severity only, not diagnostic status. The MINI alone, was used to assess both parent and youth diagnostic status.

Measures

Psychopathology

Parent diagnostic status, not severity, for current and lifetime history of psychopathology was assessed using the MINI. The MINI is a short, semi-structured interview that was designed for clinical trials and epidemiology studies to facilitate accurate data collection (Sheehan et al., 1998). The MINI consists of 17 modules in which different disorders are assessed, and answers from each module are coded on a dichotomous scale by the interviewer. The MINI is a well-validated and widely-used diagnostic measure for DSM-V illnesses and converges well with the Structural Clinical Interview for the DSM (SCID) (Sheehan et al., 1998). Adolescents' current and lifetime history of diagnostic status was assessed via the MINI-Kid. The MINI-Kid follows the same format as the MINI, but with 24 modules rather than 17. Diagnoses on the MINI-Kid converge with the well-validated Kiddie Schedule for Affective Disorders (KSADS) (Sheehan et al., 2010).

Depression Severity

Parents completed the BDI-II to assess current depressive symptom severity rather than diagnostic status. The BDI-II is a 21 item self-report measure used to assess depression symptom severity (A.T. Beck et al., 1996) and each item is rated by the participant on a scale of 0-3. The BDI-II is a well validated measure (Richter et al., 1998) and showed high internal consistency in the current sample (alpha = .90).

Anxiety Severity

Parents completed the GAD-7 to assess current anxiety symptom severity rather than diagnostic status. The GAD is a 7-item self-report measure used to assess anxiety symptom severity and each item is scored by the participant on a scale of 0-3. The GAD is well validated

and converges well with clinician ratings (Spitzer et al., 2006). In the current study, internal consistency was excellent (alpha = .91).

MRI Acquisition

Structural neuroimaging data were acquired in the sagittal plane on a GE 3T 750 Siemens scanner with a T1 weighted BRAVO pulse sequence and a 12-channel radiofrequency coil (flip angle of 15°, slice thickness was 1.0mm, 180 sagittal slices, no overlap, FOV 24.0 mm, TE of 3.06ms and TR of 7.90ms).

Brain Structure Data Analysis

Images were extracted and analyzed using FreeSurfer version 6.0 (Fischl, 2012). The FreeSurfer hippocampal module uses a probabilistic atlas to produce automated segmentation of the hippocampal substructures and amygdala nuclei that reduces risk of overlap or gaps between the structures. Processing of the images included the following: removal of non-brain tissue and the skull (Fischl et al., 2002; F. Ségonne et al., 2004), segmentation of white and deep grey matter structures (Fischl et al., 2004), intensity normalization (Sled et al., 1998), tessellation of grey and white matter boundaries (Fischl et al., 2001; Florent Ségonne et al., 2007), surface deformation and tissue calcification (Dale et al., 1999), surface inflation and registration to spherical atlas (Dale et al., 1999; Fischl et al., 1999) and cortex parcellation (Fischl et al., 2004). Subcortical volumes and cortical thickness for parcellated regions were extracted using ENIGMA (ENIGMA, 2021), and ENIGMA scripts were used to check for outliers using R-package.

Each scan went through a manual visual quality check to ensure proper segmentation and parcellations were performed. Each scan was assigned a value from 0-2 (0= fail, 1=moderate, 2=pass) and notes were made about regions that looked incorrect (i.e., did not correspond to the ENIGMA protocol with examples of typical segmentation and parcellation). Because we used the

Freesurfer hippocampal module which ensures quality parcellation and segmentation of the hippocampal subfields and amygdala nuclei (Iglesias et al., 2015), we only made manual edits to cortical regions. This process was completed by two independent raters with 98% agreement. In the case of discrepancy, raters re-rated the scans together. If scans were rated as moderate, the same independent raters conducted manual edits to the pial surface and the border between grey and white matter using the Freeview function within FreeSurfer (See Figure 1). There were initially 139 scans; after image processing and analysis of outliers, 135 participants' scans remained in the effective sample.

Additionally, while a history of depressive disorders as well as GAD and social anxiety disorder in youth was an exclusionary criterion, 11 youth participants met criteria for these disorders. This may have been because initial screening calls took place over the phone, where the child may have been within ear shot of a parent, and perhaps did not feel comfortable disclosing symptoms of depression or anxiety in front of their parent, although we cannot be certain. As such, analyses excluded those 11 youth, resulting in an effective sample of 124

Figure 1

Freeview Segmentation Indicating the Border Between Grey and White Matter
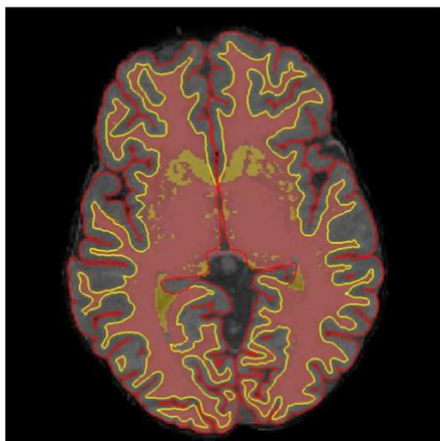
Statistical Analysis

Analyses were done in SPSS version 25 (Bolin, 2014). Bivariate correlations examined associations of parental depressive and anxiety severity with youth grey matter thickness and volume in our a priori regions of interest (ROIs). We also examined associations of adolescent age and sex with brain structure. If associations between brain structure and offspring sex or age were significant, they were controlled for in subsequent analyses. Additionally, we controlled for intracranial volume (ICV) because it was significantly associated with parental anxiety symptoms as well as subcortical regions and the fusiform. As such, controlling for ICV will allow us to ensure that effects are not due to larger or smaller total brain volume. We also examined whether parental anxiety versus depression was uniquely associated with brain regions via partial correlation analyses. The 11 youth with baseline depressive or anxiety disorders, were excluded from analyses (i.e., youth with anxiety disorders at baseline were excluded from anxiety analyses and youth with depressive disorders at baseline were excluded from depression analyses). We used the Benjamini-Hochberg method of false discovery rate (FDR) adjustment to correct for type 1 error. FDR correction was applied to each subset of analyses (i.e., Parental depression and subcortical regions controlling for sex, GAD, and ICV; parental depression and cortical regions controlling for age, GAD and ICV; parental anxiety and subcortical regions controlling for BDI, sex, and ICV; parental anxiety and cortical regions, controlling for BDI, age, and ICV). Given that we expected a specific direction of effects a priori for our ROIs, we examined one-tailed p-values in our correlations.

Results

Demographic Variables and associations of adolescent brain structure with age and sex.

Bivariate correlations (Table 3 and 4) indicated that grey matter volume in subcortical brain regions (i.e., amygdala, hippocampus) was significantly associated with adolescent sex, such that males showed larger brain volumes in subcortical regions. Thickness in cortical regions (i.e., middle temporal gyrus, inferior parietal region, fusiform) was negatively associated with adolescent age (Table 3 and 4), suggesting that as age increases, grey matter in these regions decreases. Intracranial volume (ICV) was also significantly associated with parental anxiety (Table 4) and child age (Table 3 and 4), such that higher parental anxiety was associated with lesser total brain volume and older age in offspring was associated with greater total brain volume. As such, when examining associations between parental psychopathology and offspring cortical regions, we controlled for offspring age, and when examining associations between parental psychopathology and offspring subcortical regions, we controlled for offspring sex.

Table 3

Zero Order Correlations for Parental Depression and Offspring Brain Structure

	1	2	3
1. BDI Scores	1		
2. Child Sex	-.034	1	
3. Child Age	-.006	.170*	1
4. Left Amygdala	.13	.508**	.063
5. Right Amygdala	-.072	.422**	.139
6. Left Hippocampus	-.095	.436**	.080
7. Right Hippocampus	-.089	.545**	.100
8. Left Middle Temporal Gyrus	.162*	.112	-.210*
9. Right Middle Temporal Gyrus	.105	.005	-.162*
10. Left Inferior Parietal Region	.056	.080	-.316**

11. Right Inferior Parietal Region	.075	-.001	-.241**
12. Left Fusiform	.138	.095	-.208**
13. Right Fusiform	.127	.052	-.153*
14. ICV	-.031	.557**	.095
Mean	15.29	1.38	13.59
SD	10.7	.487	1.5

** p < .01

* p< .05

Table 4

Zero Order Correlations for Parental Anxiety and Offspring Brain Structure

	1	2	3
1. GAD Scores	1		
2. Child Sex	-.178*	1	
3. Child Age	-.086	.175*	1
4. Left Amygdala	-.010	.529**	.075
5. Right Amygdala	-.077	.434**	.138
6. Left Hippocampus	-.121	.425**	.112
7. Right Hippocampus	-.117	.449**	.119
8. Left Middle Temporal Gyrus	-.019	.126	-.232**
9. Right Middle Temporal Gyrus	.170*	.007	-.178*
10. Left Inferior Parietal Region	-.115	.081	-.342**
11. Right Inferior Parietal Region	.048	-.001	-.242**
12. Left Fusiform	.099	.089	-.197**
13. Right Fusiform	.136	.059	-.158*
14. ICV	-.193*	.567**	.118
Mean	6.23	1.38	13.59
SD	5.46	.487	1.5

** p < .01

* p< .05

Parental Depressive Symptoms and Offspring Brain Structure

In our zero order correlations, higher parental depression scores were significantly associated with higher levels of grey matter in offspring's left middle temporal gyrus (*r =.162, p=.034*) (Table 2). There were no significant associations between any subcortical regions and parental depressive severity (Table 5). Controlling for sex and offspring ICV, the left middle temporal gyrus (*r=.149, p=.049*) (Figure 2A) remained significantly associated with parental depressive severity (Table 6). This effect, however, did not survive FDR correction (*FDRp =.294*).

Table 5

Associations Between Parental Depressive Severity and Offspring Subcortical Regions Controlling for ICV and Sex

	Pearson's R	FDR Corrected p-values
1. BDI Scores	1	
2. Left Amygdala	.009	0.459
3. Right Amygdala	-.117	0.194
4. Left Hippocampus	-.095	0.194
5. Right Hippocampus	-.119	0.38

** p < .01

* p < .05

Table 6

Associations Between Parental Depressive Severity and Offspring Cortical Regions Controlling for ICV and Age

	Pearson's R	FDR Corrected p-values
1. BDI Scores	1	

2. Left Middle Temporal	.149*	0.294
3. Right Middle Temporal	.085	0.262
4. Left Inferior Parietal	.033	0.358
5. Right Inferior Parietal	.049	0.351
6. Left Fusiform	.134	0.204
7. Right Fusiform	.112	0.214

** p < .01

* p < .05

Parental Anxiety Symptoms and Offspring Brain Structure

In our zero order correlations, higher parental anxiety scores were significantly associated with greater grey matter in the right middle temporal gyrus *(r=.170, p=.027)* and decreased ICV *(r=-.193, p=015)*. (Table 4). There were no significant associations between parental anxiety and offspring subcortical structures (Table 7). When controlling for offspring age and ICV, higher parental anxiety scores were associated with reduced grey matter in the left inferior parietal region *(r=-.175, p=.026)* (Table 8). Neither of these findings survived FDR correction.

Table 7

Associations Between Parental Anxiety Severity and Offspring Subcortical Regions Controlling for ICV and Sex

	Pearson's R	FDR Corrected p-values
1. GAD Scores	1	
3. Left Amygdala	.077	0.394
4. Right Amygdala	-.061	0.332
5. Left Hippocampus	-.048	0.3
6. Right Hippocampus	-.095	0.584

** p < .01

* p < .05

Table 8

Associations Between Parental Anxiety Severity and Offspring Cortical Regions Controlling for

ICV and Age

	Pearson's R	FDR Corrected p-values
1. GAD Scores	1	
2.. Left Middle Temporal	-.046	0.368
3. Right Middle Temporal	.128	0.234
4. Left Inferior Parietal	-.175*	0.156
5. Right Inferior Parietal	.005	0.477
6. Left Fusiform	.105	0.183
7. Right Fusiform	.117	0.194
** p < .01		
* p < .05		

Brain Regions Uniquely Associated with Parental Depressive versus Anxiety Severity

Controlling for offspring age, and parental symptoms of anxiety, cortical thickness in the left middle temporal gyrus (*r=.170, p=.030)* was uniquely associated with parental depressive severity (Table 10) (Figure 2A). However, this did not remain significantly associated with depression after FDR correction.

Figure 2

Significant Associations Between Increased Parental Depressive (A) and Anxiety (B) Scores and

Offspring Brain Structure

Table 9

Associations Between Parental Depressive Severity and Offspring Subcortical Regions

Controlling for Sex, ICV, and Parental Anxiety Symptoms

	Pearson's R	FDR Corrected p-values
1. BDI Scores	1	
3. Left Amygdala	-.004	0.484
4. Right Amygdala	-.086	0.516
5. Left Hippocampus	-.062	0.442
6. Right Hippocampus	-.072	0.49

** $p < .01$

* $p < .05$

Table 10

Associations Between Parental Depressive Severity and Offspring Cortical Regions Controlling

for Sex, ICV, and Parental Anxiety Symptoms

	Pearson's R	FDR Corrected p-values
1. BDI Scores	1	
2.. Left Middle Temporal	.170*	0.18
3. Right Middle Temporal	.046	0.306
4. Left Inferior Parietal	.116	0.3
5. Right Inferior Parietal	.067	0.277
6. Left Fusiform	.116	0.2
7. Right Fusiform	.073	0.316

** p < .01

* p < .05

Conversely, examining associations between parental anxiety severity and offspring brain structure, and controlling for offspring sex, age, and parental symptoms of depression, revealed that cortical thickness in the left inferior parietal region (*r=-.214, p=.009) (*Figure 2B) was uniquely associated with parental anxiety severity (Table 12). However, after FDR correction, this finding remained significant only at the trend level (*FDRp= .054).

Table 11

Associations Between Parental Anxiety Severity and Offspring Subcortical Regions Controlling for Sex, ICV, and Parental Depressive Symptoms

	Pearson's R	FDR Corrected p-values
1. GAD Scores	1	
3. Left Amygdala	.067	0.92
4. Right Amygdala	-.026	0.516
5. Left Hippocampus	-.013	0.442
6. Right Hippocampus	-.063	0.49

** p < .01

* p < .05

Table 12

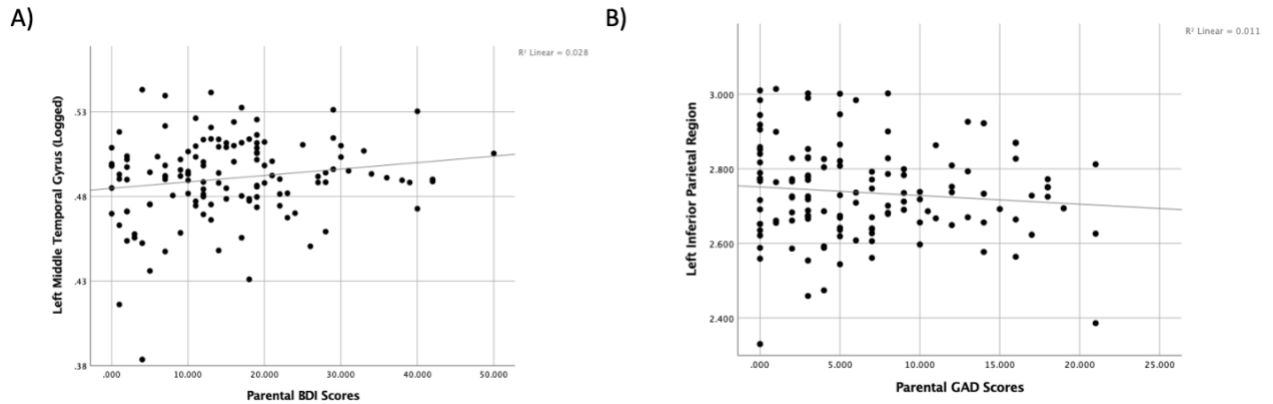*Associations Between Parental Anxiety and Offspring Cortical Regions Controlling for Age,*

ICV, and Parental Depressive Symptoms

	Pearson's R	FDR Corrected p-values
1. GAD Scores	1	
2.. Left Middle Temporal	-.120	0.276
3. Right Middle Temporal	.099	0.274
4. Left Inferior Parietal	-.214**	0.054
5. Right Inferior Parietal	-.026	0.389
6. Left Fusiform	.057	0.316
7. Right Fusiform	.075	0.304

** $p < .01$

* $p < .05$

Discussion

The aim of this study was to identify relationships between severity of parental

depressive and anxiety disorders and their offspring's cortical and subcortical grey matter in a

sample of adolescents whose parents have a history of mood and anxiety disorders. Furthermore,

we examined whether differences in cortical and subcortical grey matter in offspring were

unique to parental symptoms of depression versus anxiety. Consistent with hypotheses, our

results indicated that higher parental depressive scores were associated with greater cortical

thickness in offspring's left middle temporal gyrus, which remained significant when controlling

for offspring age and ICV. Likewise, higher parental anxiety scores were associated with greater

cortical thickness in the right middle temporal gyrus, although this finding was no longer

significant when controlling for offspring age and ICV. However, lesser grey matter in the

inferior parietal region became significantly associated with higher parental anxiety scores when

controlling for offspring age and ICV. Higher parental anxiety was also associated with lower

total brain volume. Greater cortical thickness in the left middle temporal gyrus was uniquely associated with parental depression, and lesser cortical thickness in the left inferior parietal region was uniquely associated with parental anxiety. It should be noted, however, that after FDR correction for multiple comparisons, the left inferior parietal region remained significant only at the trend level, and the left middle temporal gyrus was no longer significant.

Parental mood and anxiety psychopathology and offspring brain structure.

Results were partially consistent with our hypotheses, which we based on the findings of the extant literature examining brain structure in high-risk offspring (Kemp et al., 2022). For example, Lebel et al (2016) reported cortical thinning in the middle temporal region associated with parental depression, but like Ozalay et al (2016), our results indicated cortical thickening of the middle temporal gyrus was associated with parental depression severity. The difference in direction of effects may be explained by the differing age groups, as Lebel (2016) examined children aged 2-5, whereas Ozalay (2016) examined young adults aged 18-26, and we examined adolescents aged 11-18. Peak grey matter density occurs first in sensorimotor regions such as various temporal gyri (Giedd & Rapoport, 2010), so reduced cortical thickness of the middle temporal gyrus may represent aberrant development during childhood, whereas greater cortical thickness in the same region during adolescence and adulthood may represent aberrant development due to delayed cortical thinning which usually takes place during adolescence (Giedd & Rapoport, 2010). Results also revealed associations between elevated levels of parental anxiety and cortical thinning in the inferior parietal region. This corresponds with previous literature that identified significant negative associations between parental depression and offspring's inferior parietal region (Hao et al., 2017; Ozalay et al., 2016; Peterson et al., 2009).

The extant literature has reported associations between amygdala volumes and parental depression and anxiety, but results are not always consistent; some report larger amygdala volumes (Nickson et al., 2016) in association with parental depression, some report smaller (Chai et al., 2015), and some studies found no significant differences (Shapero et al., 2019). However, Nickson et al (2016) reported that high-risk offspring who developed depression showed smaller amygdalae at baseline and at follow-up, whereas high-risk offspring who did not develop depression showed larger amygdala volume at follow-up. This indicates that larger amygdala size may be protective against depression. Nonetheless, our results did not detect any associations between the amygdala and parental depression or anxiety severity. We may have been underpowered to detect small effect sizes in this region; we also did not employ manual quality control methods for correcting subcortical segmentation and parcellation errors, so it is possible that there was increased variance in this region that was not accounted for.

Based on previous studies, we expected to see increased parental psychopathology associated with thinning of the fusiform region, as the majority of studies to date have found this pattern of effect (Foland-Ross et al., 2015, 2016; Ozalay et al., 2016; Papmeyer et al., 2015). However, we did not find any significant associations between parental depression or anxiety severity and offspring fusiform thickness. The fusiform borders the temporal pole and upon review of our manual quality control procedures, it appears that the temporal pole was the region most affected by MRI artifacts. Because we chose not to examine the temporal pole as one of our ROIs, we did not edit this region. Therefore, due to the proximity between the temporal pole and fusiform, fusiform parcellation and segmentation may not have been reliable, which produced results contrary to previous literature.

Mechanisms Linking Parental Mental Health and Offspring Brain Structure

One potential mechanism linking parental mental health and offspring brain structure is alterations in parenting behaviours. Parental psychopathology is significantly associated with suboptimal parenting behaviour including a lack of parental energy, irritability (Errázuriz Arellano et al., 2012; Leinonen et al., 2003), negative attitudes, and flat affect (Dix & Meunier, 2009; Leinonen et al., 2003; Smith, 2004), or indirectly via marital problems (Leinonen et al., 2003; Smith, 2004), lower socioeconomic status (Smith, 2004; Waylen & Stewart-Brown, 2010), or having the child be exposed to stressful events associated with parental symptom severity such as marital disharmony, domestic violence, separation or divorce, and poverty (Smith, 2004).

Numerous studies have similarly confirmed associations between parental mental health and increased maladaptive broad parenting styles (see Lovejoy et al., 2000a for a review). For example, Leinonen et al. (2003) collected information about both parent and child mental health, quality of parenting, quality of marital interactions, and children's peer relationships and academic performance, and found that parental mental health symptom severity was associated with child outcomes via their parenting style. Fathers' depressive symptoms were associated with daughters' internalizing behaviour via punitive parenting, and mother's social dysfunction symptoms were associated with daughters externalizing symptoms via less authoritative parenting. Furthermore, Dix & Meunier (2009) discuss how various types and levels of severity of depression symptoms predict parenting styles including withdrawal of interest in the child, low responsiveness and involvement, maternal intrusiveness, and flat and negative affect towards self and child. Indeed, Kopala-Sibley et al. (2017) found that parents with a history of depression showed increased permissiveness, a maladaptive parenting style characterized by providing few guidelines or rules to the child, which was in turn associated with children's externalizing

behaviours later in childhood. There is substantial evidence that parenting in turn influences offspring structural brain development (for reviews see Bhanot et al., 2021; Belsky & De Haan, 2011; Whittle et al., 2014). For example, children who are maltreated have smaller intercranial and cerebral volumes compared to controls (Belsky & De Haan, 2011). Conversely, Whittle et al (2014) showed that positive maternal interactions predicted amygdala growth in school-aged children. Another study indicated that alterations in male hippocampus volumes are predicted by neglect, whereas female hippocampus volumes are predicted by abuse (Teicher et al., 2016).

While there are likely numerous mechanisms through which parental psychopathology may influence offspring brain structure via altered parenting, the influence of stress on brain development is likely an important consideration given that adverse parenting is likely a substantial source of stress for children and adolescents. Indeed, brain structures associated with emotion regulation such as the amygdala, hippocampus (Phillips et al., 2003; Rao et al., 2010), prefrontal and parietal regions (Parnham et al., 2016) are highly plastic and vulnerable to volumetric changes during critical development periods (Dahmen et al., 2018; Lupien et al., 2011). Stress during development can cause upregulation of the hypothalamic-pituitary-adrenal (HPA) axis, which results in sustained increases of circulating glucocorticoids. Sustained elevation of glucocorticoids such as the stress hormone, cortisol, can disrupt hippocampal cell functioning which disrupts the negative feedback mechanism responsible for shutting down the HPA axis (Carpenter et al., 2010; Tyrka et al., 2012). Both the amygdala and hippocampus are rich in glucocorticoid receptors (Dahmen et al., 2018; Pechtel et al., 2014), and elevated levels of glucocorticoids can prevent neuronal growth in the hippocampus (Tyrka et al., 2012). Furthermore, elevated glucocorticoids drive dendritic arborization in the amygdala (Hanson et al., 2015). Van Marle et al (2009) suggests that the amygdala is also thought to facilitate

enhanced sensory processing in other regions such as the fusiform. This occurs in the face of stress, when circulating catecholamines and glucocorticoids increase the cellular excitability in the amygdala, which then lowers the perceptual threshold of other sensory regions (ie. the fusiform), leading to enhanced vigilance and threat detection (van Marle et al., 2009). As a result, the impact of stress on these structures may result in semi-permanent upregulation and volumetric changes (Dahmen et al., 2018; Lupien et al., 2011; Pechtel et al., 2014; van Marle et al., 2009).

Genetics

While there is substantial evidence supporting environmental factors (e.g., parenting styles) as a link between parental psychopathology and offspring brain structure, genes also undoubtedly play a role. A recent review of the heritability of brain morphology suggests sizable estimates of heritability in cortical thickness, grey and white matter volume, and cortical surface area ranging from 60-80% (Jansen et al., 2015). Moreover, a study looking at heritability of brain structure in nine-year-old twins revealed that structures in the posterior fronto-occipital, corpus callosum, and superior longitudinal fascicles were up to 93% heritable, and structures in the amygdala and superior frontal and middle temporal cortices were up to 83% heritable (Peper et al., 2009). Knickmeyer et al., (2014) examined whether polymorphisms in psychiatric risk genes are associated with brain structure at birth. They found that grey matter in neonates was significantly associated with polymorphisms in various psychiatric risk genes (ie., DISC1 (rs821616), COMT, NRG1, APOE, ESR1 (rs9340799), and BDNF) (Knickmeyer et al., 2014), suggesting that genes associated with psychiatric illness may also influence grey matter.

A key consideration in interpreting evidence to date is that there are likely interactions between the environment provided by the parents and the genes they pass to their children (Jami

et al., 2021). Therefore, if a child shares a psychiatric risk allele with their parent, both the risk allele itself and the effects of mental health on parenting behavior (Lovejoy et al., 2000b) may interact to alter offspring brain structure. In a recent review, Jami et al. (2021) note that while genetically informed studies confirm the substantial role of genetics in offspring psychosocial outcomes, factors such as parental psychopathology and parenting also play an important role. With considerable evidence for both environmental factors (parenting) and genetic contributions (risk alleles and heritability), there is a significant gap in the literature exploring the relative contributions of genes versus parenting to offspring brain development. Moreover, there is no literature of which we are aware examining interactions between children's genes and the parenting they experience in predicting offspring brain structure.

Clinical Implications

The findings of the current study build on the growing body of literature identifying premorbid risk factors for depression and anxiety in high versus low-risk adolescents. Although previous studies have identified changes in brain structure that differentiate high risk versus low-risk adolescents, our results indicate that even within high-risk youth, increased severity of parental psychopathology is linked to alterations in brain structure, although results should be interpreted with caution, given they did not survive correction for multiple comparisons. To our knowledge, this is the first study to look at parental symptom severity's effect on adolescent offspring brain structure in a clinical sample. Results may elucidate alterations in brain structure that may confer premorbid risk for future depression or anxiety among youth already at high risk based on their family history. Extant literature on the pathophysiology of depression and anxiety points to various brain regions that are altered throughout the course of each disease (Baumann et al., 1999; Shad et al., 2012), with the caveat being that most of these studies examine patients

after the onset of psychopathology. As such, identifying whether these same brain regions are altered in people at high risk for affective disorders may inform early interventions and may improve the prognosis of disease course, as early treatment may alter development in these specific brain regions. Such associations may have implications for our understanding of which youth, among youth at risk based on their family history, are at particularly high risk for affective disorders.

Strengths and Limitations

To date, few studies have examined whether severity of parental psychopathology, as opposed to the presence or absence of a disorder, is linked to offspring brain structure. The only such studies examined maternal peri- or post-natal mental health, assessed dimensionally, and early childhood brain structure. Further, these studies were conducted in a non-clinical sample of parents (Buss et al., 2010; Qiu et al., 2013). Related to this, it is unclear if links between parental anxiety and depression during or post-pregnancy and children's brain structure persist into adolescence or adulthood. That is, it is possible that links between adult or adolescent brain structure and parental mental health are a continuation of effects that began prenatally or in early childhood. As such, a key strength of the current study was having parents with confirmed clinical diagnoses, which allowed us to account for comorbidities and measure symptoms dimensionally (i.e., symptom severity) rather than only use a categorical measure of diagnosis. This provided a novel approach to interpreting associations between parental psychopathology and offspring brain structure, as it allows us to tentatively identify those youth most at risk, in an already high-risk group of adolescents. Another strength of the current study was having a moderate sample size. This enabled us to employ manual quality control strategies to process our MRI data, which is known to be the most reliable way to reduce unexplained variance in

morphological data, and is the gold standard for quality control of brain segmentation and parcellation (Monereo-Sánchez et al., 2021). This type of quality control is generally not feasible for larger neuroimaging studies because of the time commitment required for each individual scan. Additionally, this study benefitted from having a sample of risk enriched offspring who were clinically naive at baseline (had no clinically significant symptoms of psychopathology), which allows us to tentatively suggest that offspring's own history of depression or anxiety is not influencing their brain structure in our sample.

Several limitations of the current study design should also be noted. Firstly, it is possible that parental depressive severity is not directly influencing offspring's brain structure, but instead the parent is passing down risk allele(s) associated with depression that in turn influence offspring's brain structure. Additionally, this study was cross-sectional; it is therefore unknown how parental depression or anxiety influences offspring brain development over time. Future research may benefit from longitudinal designs that begin during the perinatal period and extend into adolescence or early adulthood in order to draw conclusions about how parental mental health affects offspring brain development across the early lifespan, although such a study would be highly time and resource intensive. This will clarify whether effects seen here are persisting from perinatal or early childhood exposure to parental depression or anxiety, or if they are unique to current parental depression or anxiety severity. Given evidence that children's behaviour influences parental mental health (Allmann et al., 2016), it is also possible that there are bidirectional relationships between youth brain structure and parental psychopathology.

Another important limitation is that while modest our sample size enabled us to perform manual quality control on structural brain images, it may have also resulted in low power to detect smaller effects, especially after correction for multiple comparisons. Larger imaging

studies such as the ABCD (Pagliaccio et al., 2020) study will be well-powered to detect small effects of parental psychopathology on offspring brain structure. To our knowledge, there has been one study published to date from the ABCD dataset on examining parental depression, assessed categorically, and offspring brain structure (Pagliaccio et al., 2020). However, smaller imaging studies will likely continue to be informative as they may examine unique populations and provide more thorough characterization of parental psychopathology as well as enable better quality control of structural brain images. Effect sizes in our study were also small, suggesting that parental depressive and anxiety severity is a significant, but weak predictor of offspring brain structure.

Furthermore, this study used an ROI design. Most prior studies have chosen ROI-based study designs given a priori predictions regarding brain regions associated with certain parental psychopathologies, as such, we derived our a priori predictions based on findings of our recent review (see Kemp et al. 2022). However, ROI-based study designs may exclude potential findings from other brain regions and potentially increase the likelihood of confirmation bias. There may, however, also be limitations of whole brain analyses; multiple comparisons increase risk for Type 1 error, and smaller sample sizes may be underpowered to correct for multiple comparisons.

Furthermore, this sample is drawn from a risk-enriched study assessing premorbid risk for development of clinical depression and anxiety, and so there was no control group of youth with no familial risk. It is therefore unclear whether subclinical parental depression and anxiety symptoms in parents with no diagnosable history of depression or anxiety would be associated with offspring brain structure, although perinatal research suggests there may be (Adamson et al., 2018; Donnici et al., 2021; Lebel et al., 2016). Furthermore, majority of parents in the current

study had history of either major depressive disorder and/or an anxiety disorder, with very few having only an anxiety disorder. In our secondary analysis, we found that the left middle temporal gyrus was uniquely associated with depression and the left inferior parietal region was uniquely associated with anxiety, although these findings did not survive correction for multiple comparisons. However, future studies may benefit from examining offspring brain structure of parents with only a history of depression versus only a history of anxiety.

Conclusions

Previous literature confirms a difference in grey matter volume and cortical thickness between people with versus without depression or anxiety in addition to grey matter differences between adolescents at high-risk for depression/anxiety and their non-high-risk peers. Our findings support these conclusions; the left middle temporal gyrus was significantly and uniquely associated with parental depression severity and the left inferior parietal region was significantly and uniquely associated with higher parental anxiety scores. Additionally, findings from the current study suggest that even within a group of adolescents with a family history of depression or anxiety, there may be elevated risk for altered grey matter volume and thickness depending on parent symptom severity. Results highlight potential early biomarkers of risk and resilience for mood and anxiety disorders in at risk youth which may facilitate early identification and intervention.

References

Acosta, H., Tuulari, J., Scheinin, N., Hashempour, N., Rajasilta, O., Lavonius, T., Pelto, J., Saunavaara, V., Parkkola, R., Lähdesmäki, T., Karlsson, L., & Karlsson, H. (2020). Prenatal maternal depressive symptoms are associated with smaller amygdalar volumes of four-year-old children. *Psychiatry Research - Neuroimaging*, *304*, 111153. https://doi.org/10.1016/j.pscychresns.2020.111153

Adamson, B., Letourneau, N., & Lebel, C. (2018). Prenatal maternal anxiety and children's brain structure and function: A systematic review of neuroimaging studies. In *Journal of Affective Disorders* (Vol. 241, pp. 117–126). Elsevier B.V. https://doi.org/10.1016/j.jad.2018.08.029

Aina, Y., & Susman, J. (2006). Understanding comorbidity with depression and anxiety disorders. *The Journal of the American Osteopathic Association*, *106*(5 Suppl 2), S9-14. https://europepmc.org/article/med/16738013

Allmann, A. E. S., Kopala-Sibley, D. C., & Klein, D. N. (2016). Preschoolers' Psychopathology and Temperament Predict Mothers' Later Mood Disorders. *Journal of Abnormal Child Psychology*, *44*(3), 421–432. https://doi.org/10.1007/S10802-015-0058-Z/FIGURES/2

Amico, F., Meisenzahl, E., Koutsouleris, N., Reiser, M., Möller, H. J., & Frodl, T. (2011). Structural MRI correlates for vulnerability and resilience to major depressive disorder. *Journal of Psychiatry and Neuroscience*, *36*(1), 15–22. https://doi.org/10.1503/jpn.090186

Andersen, S. L., & Teicher, M. H. (2008). Stress, sensitive periods and maturational events in adolescent depression. *Trends in Neurosciences*, *31*(4), 183–191. https://doi.org/10.1016/J.TINS.2008.01.004

Andersen, S. L., Tomada, A., Vincow Elizabeth Valente, E. S., Ann Polcari, M., & Teicher, M. H. (2008). Preliminary Evidence for Sensitive Periods in the Effect of Childhood Sexual

Abuse on Regional Brain Development. *The Journal of Neuropsychiatry and Clinical Neurosciences*, *20*, 292–301. http://neuro.psychiatryonline.org

Andrewes, D. G., & Jenkins, L. M. (2019). The Role of the Amygdala and the Ventromedial Prefrontal Cortex in Emotional Regulation: Implications for Post-traumatic Stress Disorder. *Neuropsychology Review*. https://doi.org/10.1007/S11065-019-09398-4

Auerbach, R. P., Pisoni, A., Bondy, E., Kumar, P., Stewart, J. G., Yendiki, A., & Pizzagalli, D. A. (2017). Neuroanatomical prediction of anhedonia in adolescents. *Neuropsychopharmacology*, *42*(10), 2087–2095. https://doi.org/10.1038/npp.2017.28

Baaré, W. F. C., Vinberg, M., Knudsen, G. M., Paulson, O. B., Langkilde, A. R., Jernigan, T. L., & Kessing, L. V. (2010). Hippocampal volume changes in healthy subjects at risk of unipolar depression. *Journal of Psychiatric Research*, *44*(10), 655–662. https://doi.org/10.1016/j.jpsychires.2009.12.009

Bagshaw, M. H., Kimble, D. P., & Pribram, K. H. (1965). The GSR of monkeys during orienting and habituation and after ablation of the amygdala, hippocampus and inferotemporal cortex. *Neuropsychologia*, *3*(2), 111–119. https://doi.org/10.1016/0028-3932(65)90037-0

Baumann, B., Danos, P., Krell, D., Diekmann, S., Leschinger, A., Stauch, R., Wurthmann, C., Bernstein, H. G., & Bogerts, B. (1999). Reduced volume of limbic system-affiliated basal ganglia in mood disorders: Preliminary data from a postmortem study. *Journal of Neuropsychiatry and Clinical Neurosciences*, *11*(1), 71–78. https://doi.org/10.1176/jnp.11.1.71

Beck, A.T., Steer, R. A., & Brown, G. K. (1996). *Beck Depression Inventory-Second Edition (BDI-II) | Men's Health Initiative*. Manual for the Beck Depression Inventory-II. https://www.brown.edu/academics/public-health/research/mens-health-initiative/bdiii

Beck, Aaron T, Steer, R. A., Ball, R., & Ranieri, W. F. (1996). Comparison of Beck Depression Inventories-IA and-II in Psychiatric Outpatients. *Journal of Personality Assessment*, *67*(3), 588–597. https://doi.org/10.1207/s15327752jpa6703_13

Belsky, J., & De Haan, M. (2011). Annual research review: Parenting and children's brain development: The end of the beginning. *Journal of Child Psychology and Psychiatry and Allied Disciplines*, *52*(4), 409–428. https://doi.org/10.1111/J.1469-7610.2010.02281.X

Bhardwaj, R. D., Curtis, M. A., Spalding, K. L., Buchholz, B. A., Fink, D., Björk-Eriksson, T., Nordborg, C., Gage, F. H., Druid, H., Eriksson, P. S., & Frisén, J. (2006). Neocortical neurogenesis in humans is restricted to development. *Proceedings of the National Academy of Sciences*, *103*(33), 12564–12568. https://doi.org/10.1073/PNAS.0605177103

Boccardi, M., Almici, M., Bresciani, L., Caroli, A., Bonetti, M., Monchieri, S., Gennarelli, M., & Frisoni, G. B. (2010). Clinical and medial temporal features in a family with mood disorders. *Neuroscience Letters*, *468*(2), 93–97. https://doi.org/10.1016/j.neulet.2009.10.067

Bolin, J. H. (2014). Hayes, Andrew F. (2013). Introduction to Mediation, Moderation, and Conditional Process Analysis: A Regression-Based Approach. New York, NY: The Guilford Press. *Journal of Educational Measurement*, *51*(3), 335–337. https://doi.org/10.1111/jedm.12050

Borrell, V., & Hippenmeyer, S. (2019). *Open Peer Review Recent advances in understanding neocortical development [version 1; peer review: 2 approved]*. https://doi.org/10.12688/f1000research.20332.1

Bremner, J. D., Narayan, M., Anderson, E. R., Staib, L. H., Miller, H. L., & Charney, D. S. (2000). Hippocampal volume reduction in major depression. *American Journal of Psychiatry*, *157*(1), 115–117.

https://doi.org/10.1176/AJP.157.1.115/ASSET/IMAGES/LARGE/AU19T1.JPEG

Burhanoglu, B. B., Dinçer, G., Yilmaz, A., Ozalay, O., Uslu, O., Unaran, E., Kitis, O., & Gonul, A. S. (2021). Brain areas associated with resilience to depression in high-risk young women. *Brain Structure and Function*, *1*, 3. https://doi.org/10.1007/s00429-021-02215-w

Buss, C., Davis, E. P., Muftuler, L. T., Head, K., & Sandman, C. A. (2010). High pregnancy anxiety during mid-gestation is associated with decreased gray matter density in 6–9-year-old children. *Psychoneuroendocrinology*, *35*(1), 141–153. https://doi.org/10.1016/j.psyneuen.2009.07.010

Caetano, S. C., Fonseca, M., Hatch, J. P., Olvera, R. L., Nicoletti, M., Hunter, K., Lafer, B., Pliszka, S. R., & Soares, J. C. (2007). Medial temporal lobe abnormalities in pediatric unipolar depression. *Neuroscience Letters*, *427*(3), 142–147. https://doi.org/10.1016/j.neulet.2007.06.014

Carpenter, L. L., Gawuga, C. E., Tyrka, A. R., Lee, J. K., Anderson, G. M., & Price, L. H. (2010). Association between Plasma IL-6 Response to Acute Stress and Early-Life Adversity in Healthy Adults. *Neuropsychopharmacology*, *35*, 2617–2623. https://doi.org/10.1038/npp.2010.159

Chai, X. J., Hirshfeld-Becker, D., Biederman, J., Uchida, M., Doehrmann, O., Leonard, J. A., Salvatore, J., Kenworthy, T., Brown, A., Kagan, E., De Los Angeles, C., Whitfield-Gabrieli, S., & Gabrieli, J. D. E. (2015). Functional and structural brain correlates of risk for major depression in children with familial depression. *NeuroImage: Clinical*, *8*, 398–407. https://doi.org/10.1016/j.nicl.2015.05.004

Chen, M. C., Hamilton, J. P., & Gotlib, I. H. (2010). Decreased hippocampal volume in healthy girls at risk of depression. *Archives of General Psychiatry*, *67*(3), 270–276.

https://doi.org/10.1001/archgenpsychiatry.2009.202

Dahmen, B., Puetz, V. B., Scharke, W., Von Polier, G. G., Herpertz-Dahlmann, B., & Konrad, K. (2018). Effects of Early-Life Adversity on Hippocampal Structures and Associated HPA Axis Functions. *Developmental Neuroscience*, *40*(1), 13–22. https://doi.org/10.1159/000484238

Dale, A. M., Fischl, B., & Sereno, M. I. (1999). Cortical surface-based analysis: I. Segmentation and surface reconstruction. *NeuroImage*, *9*(2), 179–194. https://doi.org/10.1006/nimg.1998.0395

Davey, J., Thompson, H. E., Hallam, G., Karapanagiotidis, T., Murphy, C., De Caso, I., Krieger-Redwood, K., Bernhardt, B. C., Smallwood, J., & Jefferies, E. (2016). Exploring the role of the posterior middle temporal gyrus in semantic cognition: Integration of anterior temporal lobe with executive processes. *NeuroImage*, *137*, 165–177. https://doi.org/10.1016/J.NEUROIMAGE.2016.05.051

De Bellis, M. D., Keshavan, M. S., Shifflett, H., Iyengar, S., Dahl, R. E., Axelson, D. A., Birmaher, B., Hall, J., Moritz, G., & Ryan, N. D. (2002). Superior temporal gyrus volumes in pediatric generalized anxiety disorder. *Biological Psychiatry*, *51*(7), 553–562. https://doi.org/10.1016/S0006-3223(01)01375-0

Devinsky, O., Morrell, M. J., & Vogt, B. A. (1995). Review article: Contributions of anterior cingulate cortex to behaviour. In *Brain* (Vol. 118, Issue 1, pp. 279–306). Oxford Academic. https://doi.org/10.1093/brain/118.1.279

Dix, T., & Meunier, L. N. (2009). Depressive symptoms and parenting competence: An analysis of 13 regulatory processes. *Developmental Review*, *29*(1), 45–68. https://doi.org/10.1016/j.dr.2008.11.002

Donnici, C., Long, X., Dewey, D., Letourneau, N., Landman, B., Huo, Y., & Lebel, C. (2021).

　　Prenatal and postnatal maternal anxiety and amygdala structure and function in young

　　children. *Scientific Reports*, *11*(1), 1–12. https://doi.org/10.1038/s41598-021-83249-2

Duffy, A., Lewitzka, U., Doucette, S., Andreazza, A., & Grof, P. (2012). Biological indicators of

　　illness risk in offspring of bipolar parents: Targeting the hypothalamic-pituitary-adrenal axis

　　and immune system. *Early Intervention in Psychiatry*, *6*(2), 128–137.

　　https://doi.org/10.1111/j.1751-7893.2011.00323.x

Durmusoglu, E., Ugurlu, O., Akan, S., Simsek, F., Kizilates, G., Kitis, O., Ozkul, B. A., Eker, C.,

　　Coburn, K. L., & Gonul, A. S. (2018). Hippocampal shape alterations in healthy young

　　women with familial risk for unipolar depression. *Comprehensive Psychiatry*, *82*, 7–13.

　　https://doi.org/10.1016/j.comppsych.2018.01.004

Errázuriz Arellano, P. A., Harvey, E. A., & Thakar, D. A. (2012). A Longitudinal Study of the

　　Relation Between Depressive Symptomatology and Parenting Practices. *Family Relations*,

　　61(2), 271–282. https://doi.org/10.1111/j.1741-3729.2011.00694.x

Fischl, B. (2012). FreeSurfer. In *NeuroImage* (Vol. 62, Issue 2, pp. 774–781). Academic Press.

　　https://doi.org/10.1016/j.neuroimage.2012.01.021

Fischl, B., Liu, A., & Dale, A. M. (2001). Automated manifold surgery: Constructing

　　geometrically accurate and topologically correct models of the human cerebral cortex. *IEEE*

　　Transactions on Medical Imaging, *20*(1), 70–80. https://doi.org/10.1109/42.906426

Fischl, B., Salat, D. H., Busa, E., Albert, M., Dieterich, M., Haselgrove, C., Van Der Kouwe, A.,

　　Killiany, R., Kennedy, D., Klaveness, S., Montillo, A., Makris, N., Rosen, B., & Dale, A.

　　M. (2002). Whole brain segmentation: Automated labeling of neuroanatomical structures in

　　the human brain. *Neuron*, *33*(3), 341–355. https://doi.org/10.1016/S0896-6273(02)00569-X

Fischl, B., Salat, D. H., Van Der Kouwe, A. J. W., Makris, N., Ségonne, F., Quinn, B. T., & Dale, A. M. (2004). Sequence-independent segmentation of magnetic resonance images. *NeuroImage*, *23*(SUPPL. 1), S69–S84. https://doi.org/10.1016/j.neuroimage.2004.07.016

Fischl, B., Sereno, M. I., & Dale, A. M. (1999). Cortical surface-based analysis: II. Inflation, flattening, and a surface-based coordinate system. *NeuroImage*, *9*(2), 195–207. https://doi.org/10.1006/nimg.1998.0396

Foland-Ross, L. C., Behzadian, N., LeMoult, J., & Gotlib, I. H. (2016). Concordant Patterns of Brain Structure in Mothers with Recurrent Depression and Their Never-Depressed Daughters. *Developmental Neuroscience*, *38*(2), 115–123. https://doi.org/10.1159/000444448

Foland-Ross, L. C., Gilbert, B. L., Joormann, J., & Gotlib, I. H. (2015). Neural markers of familial risk for depression: An investigation of cortical thickness abnormalities in healthy adolescent daughters of mothers with recurrent depression. *Journal of Abnormal Psychology*, *124*(3), 476–485. https://doi.org/10.1037/abn0000050

Gasquoine, P. G. (2014). Contributions of the insula to cognition and emotion. *Neuropsychology Review*, *24*(2), 77–87. https://doi.org/10.1007/S11065-014-9246-9/TABLES/1

Geidd, J. N. (2004). Structural magnetic resonance imaging of the adult brain. *Annals of the New York Academy of Sciences*, *1021*, 77–85. http://thesciencenetwork.org/docs/BrainsRUs/ANYAS_2004_Giedd.pdf

Giedd, J. N., & Rapoport, J. L. (2010). Structural MRI of Pediatric Brain Development: What Have We Learned and Where Are We Going? *Neuron*, *67*(5), 728–734. https://doi.org/10.1016/J.NEURON.2010.08.040

Gogtay, N., Giedd, J. N., Lusk, L., Hayashi, K. M., Greenstein, D., Vaituzis, A. C., Nugent, T.

F., Herman, D. H., Clasen, L. S., Toga, A. W., Rapoport, J. L., & Thompson, P. M. (2004).

Dynamic mapping of human cortical development during childhood through early

adulthood. *Proceedings of the National Academy of Sciences*, *101*(21), 8174–8179.

https://doi.org/10.1073/PNAS.0402680101

Gold, A. L., Steuber, E. R., White, L. K., Pacheco, J., Sachs, J. F., Pagliaccio, D., Berman, E.,

Leibenluft, E., & Pine, D. S. (2017). Cortical thickness and subcortical gray matter volume

in pediatric anxiety disorders. *Neuropsychopharmacology*, *42*(12), 2423–2433.

https://doi.org/10.1038/npp.2017.83

Gotlib, I. H., Goodman, S. H., & Humphreys, K. L. (2020). Studying the Intergenerational

Transmission of Risk for Depression: Current Status and Future Directions. *Current

Directions in Psychological Science*, *29*(2), 174–179.

https://doi.org/10.1177/0963721420901590

Grieve, S. M., Korgaonkar, M. S., Koslow, S. H., Gordon, E., & Williams, L. M. (2013).

Widespread reductions in gray matter volume in depression. *NeuroImage: Clinical*, *3*, 332–

339. https://doi.org/10.1016/j.nicl.2013.08.016

Hajek, T., Cullis, J., Novak, T., Kopecek, M., Blagdon, R., Propper, L., Stopkova, P., Duffy, A.,

Hoschl, C., Uher, R., Paus, T., Young, L. T., & Alda, M. (2013). Brain structural signature

of familial predisposition for bipolar disorder: Replicable evidence for involvement of the

right inferior frontal gyrus. *Biological Psychiatry*, *73*(2), 144–152.

https://doi.org/10.1016/j.biopsych.2012.06.015

Hanson, J. L., Nacewicz, B. M., Sutterer, M. J., Cayo, A. A., Schaefer, S. M., Rudolph, K. D.,

Shirtcliff, E. A., Pollak, S. D., & Davidson, R. J. (2015). Behavioral problems after early

life stress: Contributions of the hippocampus and amygdala. *Biological Psychiatry*, *77*(4),

314–323. https://doi.org/10.1016/J.BIOPSYCH.2014.04.020

Hao, X., Talati, A., Shankman, S. A., Liu, J., Kayser, J., Tenke, C. E., Warner, V., Semanek, D., Wickramaratne, P. J., Weissman, M. M., & Posner, J. (2017). Stability of Cortical Thinning in Persons at Increased Familial Risk for Major Depressive Disorder Across 8 Years. *Biological Psychiatry: Cognitive Neuroscience and Neuroimaging*, *2*(7), 619–625. https://doi.org/10.1016/j.bpsc.2017.04.009

Hastings, R. S., Parsey, R. V., Oquendo, M. A., Arango, V., & Mann, J. J. (2003). Volumetric Analysis of the Prefrontal Cortex, Amygdala, and Hippocampus in Major Depression. *Neuropsychopharmacology 2004 29:5*, *29*(5), 952–959. https://doi.org/10.1038/sj.npp.1300371

Hastings, R. S., Parsey, R. V., Oquendo, M. A., Arango, V., & Mann, J. J. (2004). Volumetric analysis of the prefrontal cortex, amygdala, and hippocampus in major depression. *Neuropsychopharmacology*, *29*(5), 952–959. https://doi.org/10.1038/sj.npp.1300371

Iglesias*, J. E., Augustinack, J. C., Nguyen, K., Player, C. M., Player, A., Wright, M., Roy, N., Frosch, [Matthew P., McKee, A. C., Wald, L. L., Fischl, B., & Leemput, K. Van. (2015). A computational atlas of the hippocampal formation using ex vivo, ultra-high resolution MRI: Application to adaptive segmentation of in vivo MRI. *NeuroImage*, *115*, 117–137.

James, S. L., Abate, D., Abate, K. H., Abay, S. M., Abbafati, C., Abbasi, N., Abbastabar, H., Abd-Allah, F., Abdela, J., Abdelalim, A., Abdollahpour, I., Abdulkader, R. S., Abebe, Z., Abera, S. F., Abil, O. Z., Abraha, H. N., Abu-Raddad, L. J., Abu-Rmeileh, N. M. E., Accrombessi, M. M. K., … Murray, C. J. L. (2018). Global, regional, and national incidence, prevalence, and years lived with disability for 354 Diseases and Injuries for 195 countries and territories, 1990-2017: A systematic analysis for the Global Burden of

Disease Study 2017. *The Lancet*, *392*(10159), 1789–1858. https://doi.org/10.1016/S0140-6736(18)32279-7

Jami, E. S., Hammerschlag, A. R., Bartels, M., & Middeldorp, C. M. (2021). Parental characteristics and offspring mental health and related outcomes: a systematic review of genetically informative literature. *Translational Psychiatry 2021 11:1*, *11*(1), 1–38. https://doi.org/10.1038/s41398-021-01300-2

Johnson, E. O., Roth, T., & Breslau, N. (2006). The association of insomnia with anxiety disorders and depression: Exploration of the direction of risk. *Journal of Psychiatric Research*, *40*(8), 700–708. https://doi.org/10.1016/J.JPSYCHIRES.2006.07.008

Kemp, J. V. A., Bernier, E., Lebel, C., & Kopala-Sibley, D. C. (2022). Associations Between Parental Mood and Anxiety Psychopathology and Offspring Brain Structure: A Scoping Review. *Clinical Child and Family Psychology Review*. https://doi.org/10.1007/s10567-022-00393-5

Kempermann, G., Gage, F. H., Aigner, L., Song, H., Curtis, M. A., Thuret, S., Kuhn, H. G., Jessberger, S., Frankland, P. W., Cameron, H. A., Gould, E., Hen, R., Abrous, D. N., Toni, N., Schinder, A. F., Zhao, X., Lucassen, P. J., & Frisén, J. (2018). Human Adult Neurogenesis: Evidence and Remaining Questions. *Cell Stem Cell*, *23*(1), 25–30. https://doi.org/10.1016/J.STEM.2018.04.004

Kessler, R. C., Berglund, P., Demler, O., Jin, R., Merikangas, K. R., & Walters, E. E. (2005). Lifetime prevalence and age-of-onset distributions of DSM-IV disorders in the national comorbidity survey replication. In *Archives of General Psychiatry* (Vol. 62, Issue 6, pp. 593–602). American Medical Association. https://doi.org/10.1001/archpsyc.62.6.593

Knickmeyer, R. C., Wang, J., Zhu, H., Geng, X., Woolson, S., Hamer, R. M., Konneker, T., Lin,

W., Styner, M., & Gilmore, J. H. (2014). Common Variants in Psychiatric Risk Genes

  Predict Brain Structure at Birth. *Cerebral Cortex*, *24*(5), 1230–1246.

  https://doi.org/10.1093/CERCOR/BHS401

Lebel, C., Walton, M., Letourneau, N., Giesbrecht, G. F., Kaplan, B. J., & Dewey, D. (2016).

  Prepartum and Postpartum Maternal Depressive Symptoms Are Related to Children's Brain

  Structure in Preschool. *Biological Psychiatry*, *80*(11), 859–868.

  https://doi.org/10.1016/j.biopsych.2015.12.004

Leinonen, J. A., Solantaus, T. S., & Punamäki, R. L. (2003). Parental mental health and

  children's adjustment: The quality of marital interaction and parenting as mediating factors.

  Journal of Child Psychology and Psychiatry and Allied Disciplines, *44*(2), 227–241.

  https://doi.org/10.1111/1469-7610.t01-1-00116

Leung, K. K., Lee, T. M. C., Wong, M. M. C., Li, L. S. W., Yip, P. S. F., & Khong, P. L. (2009).

  Neural correlates of attention biases of people with major depressive disorder: a voxel-

  based morphometric study. *Psychological Medicine*, *39*(7), 1097–1106.

  https://doi.org/10.1017/S0033291708004546

Liao, M., Yang, F., Zhang, Y., He, Z., Su, L., & Li, L. (2014). Lack of gender effects on gray

  matter volumes in adolescent generalized anxiety disorder. *Journal of Affective Disorders*,

  155(1), 278–282. https://doi.org/10.1016/j.jad.2013.10.049

Liu, Q., He, H., Yang, J., Feng, X., Zhao, F., & Lyu, J. (2020). Changes in the global burden of

  depression from 1990 to 2017: Findings from the Global Burden of Disease study. *Journal*

  of Psychiatric Research, *126*, 134–140. https://doi.org/10.1016/j.jpsychires.2019.08.002

Lovejoy, M. C., Graczyk, P. A., O'Hare, E., & Neuman, G. (2000a). Maternal depression and

  parenting behavior: A meta-analytic review. *Clinical Psychology Review*, *20*(5), 561–592.

https://doi.org/10.1016/S0272-7358(98)00100-7

Lovejoy, M. C., Graczyk, P. A., O'Hare, E., & Neuman, G. (2000b). Maternal depression and

parenting behavior: A meta-analytic review. *Clinical Psychology Review*, *20*(5), 561–592.

https://doi.org/10.1016/S0272-7358(98)00100-7

Lupien, S. J., Parent, S., Evans, A. C., Tremblay, R. E., Zelazo, P. D., Corbo, V., Pruessner, J.

C., & Séguin, J. R. (2011). Larger amygdala but no change in hippocampal volume in 10-

year-old children exposed to maternal depressive symptomatology since birth. *Proceedings*

of the National Academy of Sciences, *108*(34), 14324–14329.

https://doi.org/10.1073/PNAS.1105371108

Machado-de-Sousa, J. P., Osório, F. de L., Jackowski, A. P., Bressan, R. A., Chagas, M. H. N.,

Torro-Alves, N., DePaula, A. L. D., Crippa, J. A. S., & Hallak, J. E. C. (2014). Increased

Amygdalar and Hippocampal Volumes in Young Adults with Social Anxiety. *PLoS ONE*,

9(2), e88523. https://doi.org/10.1371/journal.pone.0088523

Maciejewski, D., Hillegers, M., & Penninx, B. (2018). Offspring of parents with mood disorders:

Time for more transgenerational research, screening and preventive intervention for this

high-risk population. *Current Opinion in Psychiatry*, *31*(4), 349–357.

https://doi.org/10.1097/YCO.0000000000000423

MacMaster, F. P., Mirza, Y., Szeszko, P. R., Kmiecik, L. E., Easter, P. C., Taormina, S. P.,

Lynch, M., Rose, M., Moore, G. J., & Rosenberg, D. R. (2008). Amygdala and

Hippocampal Volumes in Familial Early Onset Major Depressive Disorder. *Biological*

Psychiatry, *63*(4), 385–390. https://doi.org/10.1016/j.biopsych.2007.05.005

Macoveanu, J., Baaré, W., Madsen, K. H., Kessing, L. V., Siebner, H. R., & Vinberg, M. (2018).

Risk for affective disorders is associated with greater prefrontal gray matter volumes: A

prospective longitudinal study. *NeuroImage: Clinical*, *17*, 786–793.

https://doi.org/10.1016/j.nicl.2017.12.011

Mannie, Z. N., Filippini, N., Williams, C., Near, J., MacKay, C. E., & Cowen, P. J. (2014).

Structural and functional imaging of the hippocampus in young people at familial risk of

depression. *Psychological Medicine*, *44*(14), 2939–2948.

https://doi.org/10.1017/S0033291714000580

Milham, M. P., Nugent, A. C., Drevets, W. C., Dickstein, D. S., Leibenluft, E., Ernst, M.,

Charney, D., & Pine, D. S. (2005). Selective reduction in amygdala volume in pediatric

anxiety disorders: A voxel-based morphometry investigation. *Biological Psychiatry*, *57*(9),

961–966. https://doi.org/10.1016/J.BIOPSYCH.2005.01.038

Mills, K. L., Goddings, A. L., Herting, M. M., Meuwese, R., Blakemore, S. J., Crone, E. A.,

Dahl, R. E., Güroğlu, B., Raznahan, A., Sowell, E. R., & Tamnes, C. K. (2016). Structural

brain development between childhood and adulthood: Convergence across four longitudinal

samples. *NeuroImage*, *141*, 273–281.

https://doi.org/10.1016/J.NEUROIMAGE.2016.07.044

Mohamed, I. I., Ahmad, H. E. K., Hassaan, S. H., & Hassan, S. M. (2020). Assessment of

anxiety and depression among substance use disorder patients: a case-control study. *Middle

East Current Psychiatry*, *27*(1), 1–8. https://doi.org/10.1186/S43045-020-00029-

W/TABLES/5

Monereo-Sánchez, J., de Jong, J. J. A., Drenthen, G. S., Beran, M., Backes, W. H., Stehouwer,

C. D. A., Schram, M. T., Linden, D. E. J., & Jansen, J. F. A. (2021). Quality control

strategies for brain MRI segmentation and parcellation: Practical approaches and

recommendations - insights from the Maastricht study. *NeuroImage*, *237*, 118174.

https://doi.org/10.1016/J.NEUROIMAGE.2021.118174

Montag, C., Weber, B., Fliessbach, K., Elger, C., & Reuter, M. (2009). The BDNF Val66Met
polymorphism impacts parahippocampal and amygdala volume in healthy humans:
incremental support for a genetic risk factor for depression. *Psychological Medicine*,
39(11), 1831–1839. https://doi.org/10.1017/S0033291709005509

Moon, C.-M., Kim, G.-W., & Jeong, G.-W. (2014). Whole-brain gray matter volume
abnormalities in patients with generalized anxiety disorder. *NeuroReport*, *25*(3), 184–189.
https://doi.org/10.1097/WNR.0000000000000100

Morawetz, C., Bode, S., Baudewig, J., Kirilina, E., & Heekeren, H. R. (2016). Changes in
Effective Connectivity Between Dorsal and Ventral Prefrontal Regions Moderate Emotion
Regulation. *Cerebral Cortex*, *26*(5), 1923–1937. https://doi.org/10.1093/CERCOR/BHV005

Mueller, S. C., Aouidad, A., Gorodetsky, E., Goldman, D., Pine, D. S., & Ernst, M. (2013). Gray
matter volume in adolescent anxiety: An impact of the brain-derived neurotrophic factor
Val66met polymorphism? *Journal of the American Academy of Child and Adolescent
Psychiatry*, *52*(2), 184–195. https://doi.org/10.1016/j.jaac.2012.11.016

Müller, V. I., Cieslik, E. C., Kellermann, T. S., & Eickhoff, S. B. (2014). Crossmodal emotional
integration in major depression. *Social Cognitive and Affective Neuroscience*, *9*(6), 839–
848. https://doi.org/10.1093/SCAN/NST057

Müller, V. I., Cieslik, E. C., Laird, A. R., Fox, P. T., & Eickhoff, S. B. (2013). Dysregulated left
inferior parietal activity in schizophrenia and depression: Functional connectivity and
characterization. *Frontiers in Human Neuroscience*, *0*(MAY), 268.
https://doi.org/10.3389/FNHUM.2013.00268/BIBTEX

Nguyen, D. T., Dedding, C., Pham, T. T., Wright, P., & Bunders, J. (2013). Depression, anxiety,

and suicidal ideation among Vietnamese secondary school students and proposed solutions:
A cross-sectional study. *BMC Public Health*, *13*(1), 1–10. https://doi.org/10.1186/1471-
2458-13-1195/TABLES/4

Nickson, T., Chan, S. W. Y., Papmeyer, M., Romaniuk, L., Macdonald, A., Stewart, T., Kielty,
S., Lawrie, S. M., Hall, J., Sussmann, J. E., McIntosh, A. M., & Whalley, H. C. (2016).
Prospective longitudinal voxel-based morphometry study of major depressive disorder in
young individuals at high familial risk. *Psychological Medicine*, *46*(11), 2351–2361.
https://doi.org/10.1017/S0033291716000519

Nielsen, J. D., Mennies, R. J., & Olino, T. M. (2020). Application of a diathesis-stress model to
the interplay of cortical structural development and emerging depression in youth. *Clinical
Psychology Review*, *82*(September 2019), 101922.
https://doi.org/10.1016/j.cpr.2020.101922

Opel, N., Cearns, M., Clark, S., Toben, C., Grotegerd, D., Heindel, W., Kugel, H., Teuber, A.,
Minnerup, H., Berger, K., Dannlowski, U., & Baune, B. T. (2019). Large-scale evidence for
an association between low-grade peripheral inflammation and brain structural alterations in
major depression in the BiDirect study. *Journal of Psychiatry & Neuroscience : JPN*, *44*(6),
423–431. https://doi.org/10.1503/jpn.180208

Ozalay, O., Aksoy, B., Tunay, S., Simsek, F., Chandhoki, S., Kitis, O., Eker, C., & Gonul, A. S.
(2016). Cortical thickness and VBM in young women at risk for familial depression and
their depressed mothers with positive family history. *Psychiatry Research - Neuroimaging*,
252, 1–9. https://doi.org/10.1016/j.pscychresns.2016.04.004

Pagliaccio, D., Alqueza, K. L., Marsh, R., & Auerbach, R. P. (2020). Brain Volume
Abnormalities in Youth at High Risk for Depression: Adolescent Brain and Cognitive

Development Study. *Journal of the American Academy of Child and Adolescent Psychiatry*, *59*(10), 1178–1188. https://doi.org/10.1016/j.jaac.2019.09.032

Papmeyer, M., Giles, S., Sussmann, J. E., Kielty, S., Stewart, T., Lawrie, S. M., Whalley, H. C., & McIntosh, A. M. (2015). Cortical thickness in individuals at high familial risk of mood disorders as they develop major depressive disorder. *Biological Psychiatry*, *78*(1), 58–66. https://doi.org/10.1016/j.biopsych.2014.10.018

Parnham, M. J., & Buckingham, J. C. (2016). Milestones in Drug Therapy Series Editors. *Bipolar Depression: Molecular Neurobiology, Clinical Diagnosis, and Pharmacotherapy*, *2*, 95. http://www.springer.com/series/4991

Pechtel, P., Lyons-Ruth, K., Anderson, C. M., & Teicher, M. H. (2014). Sensitive periods of amygdala development: The role of maltreatment in preadolescence. *NeuroImage*, *97*, 236–244. https://doi.org/10.1016/J.NEUROIMAGE.2014.04.025

Peterson, B. S., Warner, V., Bansal, R., Zhu, H., Hao, X., Liu, J., Durkin, K., Adams, P. B., Wickramaratne, P., & Weissman, M. M. (2009). Cortical thinning in persons at increased familial risk for major depression. *Proceedings of the National Academy of Sciences of the United States of America*, *106*(15), 6273–6278. https://doi.org/10.1073/pnas.0805311106

Phan, K. L., Wager, T., Taylor, S. F., & Liberzon, I. (2002). Functional neuroanatomy of emotion: A meta-analysis of emotion activation studies in PET and fMRI. In *NeuroImage* (Vol. 16, Issue 2, pp. 331–348). Academic Press. https://doi.org/10.1006/nimg.2002.1087

Phillips, M. L., Drevets, W. C., Rauch, S. L., & Lane, R. (2003). Neurobiology of emotion perception I: The neural basis of normal emotion perception. In *Biological Psychiatry* (Vol. 54, Issue 5, pp. 504–514). Elsevier Inc. https://doi.org/10.1016/S0006-3223(03)00168-9

Qiu, A., Rifkin-Graboi, A., Chen, H., Chong, Y.-S., Kwek, K., Gluckman, P. D., Fortier, M. V,

& Meaney, M. J. (2013). Maternal anxiety and infants' hippocampal development: timing

matters. *Translational Psychiatry*, *3*(9), e306–e306. https://doi.org/10.1038/tp.2013.79

Rao, U., Chen, L. A., Bidesi, A. S., Shad, M. U., Thomas, M. A., & Hammen, C. L. (2010).

Hippocampal Changes Associated with Early-Life Adversity and Vulnerability to

Depression. *Biological Psychiatry*, *67*(4), 357–364.

https://doi.org/10.1016/j.biopsych.2009.10.017

Richter, P., Werner, J., Heerlein, A., Kraus, A., & Sauer, H. (1998). On the validity of the Beck

Depression Inventory. A review. In *Psychopathology* (Vol. 31, Issue 3, pp. 160–168).

Karger Publishers. https://doi.org/10.1159/000066239

Roddy, D. W., Farrell, C., Doolin, K., Roman, E., Tozzi, L., Frodl, T., O'Keane, V., &

O'Hanlon, E. (2019). The Hippocampus in Depression: More Than the Sum of Its Parts?

Advanced Hippocampal Substructure Segmentation in Depression. *Biological Psychiatry*,

85(6), 487–497. https://doi.org/10.1016/j.biopsych.2018.08.021

Rolls, E. T. (2004). The functions of the orbitofrontal cortex. *Brain and Cognition*, *55*(1), 11–29.

https://doi.org/10.1016/S0278-2626(03)00277-X

Saleh, K., Carballedo, A., Lisiecka, D., Fagan, A. J., Connolly, G., Boyle, G., & Frodl, T. (2012).

Impact of family history and depression on amygdala volume. *Psychiatry Research -

Neuroimaging*, *203*(1), 24–30. https://doi.org/10.1016/j.pscychresns.2011.10.004

Schienle, A., Ebner, F., & Schäfer, A. (2011). Localized gray matter volume abnormalities in

generalized anxiety disorder. *European Archives of Psychiatry and Clinical Neuroscience*,

261(4), 303–307. https://doi.org/10.1007/s00406-010-0147-5

Schmaal, L., Hibar, D.P., Samann, P.G., Hall, G.B., Baune, B.T., Jahanshad, N., Cheung, J.W.,

van Erp, T.G., Bos, D., Ikram, M.A., Vernooij, M.W., Niessen, W.J., Tiemeier, H. (2016).

Cortical abnormalities in adults and adolescents with major depression based on brain scans from 20 cohorts worldwide in the ENIGMA major depressive disorder working group. *Molecular Psychiatry*, *22*, 900–909.

Schmaal, L., Hibar, D. P., Sämann, P. G., Hall, G. B., Baune, B. T., Jahanshad, N., Cheung, J. W., van Erp, T. G. M., Bos, D., Ikram, M. A., Vernooij, M. W., Niessen, W. J., Tiemeier, H., Hofman, A., Wittfeld, K., Grabe, H. J., Janowitz, D., Bülow, R., Selonke, M., … Veltman, D. J. (2017). Cortical abnormalities in adults and adolescents with major depression based on brain scans from 20 cohorts worldwide in the ENIGMA Major Depressive Disorder Working Group. *Molecular Psychiatry*, *22*(6), 900–909. https://doi.org/10.1038/mp.2016.60

Ségonne, F., Dale, A. M., Busa, E., Glessner, M., Salat, D., Hahn, H. K., & Fischl, B. (2004). A hybrid approach to the skull stripping problem in MRI. *NeuroImage*, *22*(3), 1060–1075. https://doi.org/10.1016/j.neuroimage.2004.03.032

Ségonne, Florent, Pacheco, J., & Fischl, B. (2007). Geometrically accurate topology-correction of cortical surfaces using nonseparating loops. *IEEE Transactions on Medical Imaging*, *26*(4), 518–529. https://doi.org/10.1109/TMI.2006.887364

Shad, M. U., Muddasani, S., & Rao, U. (2012). Gray matter differences between healthy and depressed adolescents: A voxel-based morphometry study. *Journal of Child and Adolescent Psychopharmacology*, *22*(3), 190–197. https://doi.org/10.1089/cap.2011.0005

Shapero, B. G., Chai, X. J., Vangel, M., Biederman, J., Hoover, C. S., Whitfield-Gabrieli, S., Gabrieli, J. D. E., & Hirshfeld-Becker, D. R. (2019). Neural markers of depression risk predict the onset of depression. *Psychiatry Research - Neuroimaging*, *285*, 31–39. https://doi.org/10.1016/j.pscychresns.2019.01.006

Shaw, P., Kabani, N. J., Lerch, J. P., Eckstrand, K., Lenroot, R., Gogtay, N., Greenstein, D., Clasen, L., Evans, A., Rapoport, J. L., Giedd, J. N., & Wise, S. P. (2008). Neurodevelopmental Trajectories of the Human Cerebral Cortex. *Journal of Neuroscience*, *28*(14), 3586–3594. https://doi.org/10.1523/JNEUROSCI.5309-07.2008

Sheehan, D. V., Lecrubier, Y., Sheehan, K. H., Amorim, P., Janavs, J., Weiller, E., Hergueta, T., Baker, R., & Dunbar, G. C. (1998). *The Mini-International Neuropsychiatric Interview (M.I.N.I): The development and validation of a structured diagnostic psychiatric interview for DSM-IV and ICD-10. - PsycNET*. The Journal of Clinical Psychiatry,. https://psycnet.apa.org/record/1998-03251-004

Sheehan, David V., Sheehan, K. H., Shytle, R. D., Janavs, J., Bannon, Y., Rogers, J. E., Milo, K. M., Stock, S. L., & Wilkinson, B. (2010). Reliability and validity of the mini international neuropsychiatric interview for children and adolescents (MINI-KID). *Journal of Clinical Psychiatry*, *71*(3), 313–326. https://doi.org/10.4088/JCP.09m05305whi

Sheline, Y. I., Gado, M. H., & Price, J. L. (1998). Amygdala core nuclei volumes are decreased in recurrent major depression. *NeuroReport*, *9*(9), 2023–2028. https://doi.org/10.1097/00001756-199806220-00021

Sheline, Y. I., Sanghavi, M., Mintun, M. A., & Gado, M. H. (1999). Depression Duration But Not Age Predicts Hippocampal Volume Loss in Medically Healthy Women with Recurrent Major Depression. *Journal of Neuroscience*, *19*(12), 5034–5043. https://doi.org/10.1523/JNEUROSCI.19-12-05034.1999

Sled, J. G., Zijdenbos, A. P., & Evans, A. C. (1998). A nonparametric method for automatic correction of intensity nonuniformity in mri data. *IEEE Transactions on Medical Imaging*, *17*(1), 87–97. https://doi.org/10.1109/42.668698

Smith, M. (2004). Parental mental health: disruptions to parenting and outcomes for children. *Child <html_ent Glyph="@amp;" Ascii="&"/> Family Social Work*, *9*(1), 3–11. https://doi.org/10.1111/j.1365-2206.2004.00312.x

Sowell, E. R., Peterson, B. S., Thompson, P. M., Welcome, S. E., Henkenius, A. L., & Toga, A. W. (2003). Mapping cortical change across the human life span. *Nature Neuroscience 2003 6:3*, *6*(3), 309–315. https://doi.org/10.1038/nn1008

Spitzer, R. L., Kroenke, K., Williams, J. B. W., & Löwe, B. (2006). A brief measure for assessing generalized anxiety disorder: The GAD-7. *Archives of Internal Medicine*, *166*(10), 1092–1097. https://doi.org/10.1001/archinte.166.10.1092

Stringaris, A. (2017). Editorial: What is depression? *Journal of Child Psychology and Psychiatry*, *58*(12), 1287–1289. https://doi.org/10.1111/JCPP.12844

Talati, A., Weissman, M. M., & Hamilton, S. P. (2013). Using the high-risk family design to identify biomarkers for major depression. *Philosophical Transactions of the Royal Society B: Biological Sciences*, *368*(1615). https://doi.org/10.1098/rstb.2012.0129

Tamnes, C. K., Herting, M. M., Goddings, A. L., Meuwese, R., Blakemore, S. J., Dahl, R. E., Güroğlu, B., Raznahan, A., Sowell, E. R., Crone, E. A., & Mills, K. L. (2017). Development of the cerebral cortex across adolescence: A multisample study of inter-related longitudinal changes in cortical volume, surface area, and thickness. *Journal of Neuroscience*, *37*(12), 3402–3412. https://doi.org/10.1523/JNEUROSCI.3302-16.2017

Teicher, M. H., Samson, J. A., Anderson, C. M., & Ohashi, K. (2016). The effects of childhood maltreatment on brain structure, function and connectivity. *Nature Reviews Neuroscience 2016 17:10*, *17*(10), 652–666. https://doi.org/10.1038/nrn.2016.111

Tyrka, A. R., Price, L. H., Marsit, C., Walters, O. C., & Carpenter, L. L. (2012). Childhood

Adversity and Epigenetic Modulation of the Leukocyte Glucocorticoid Receptor:
Preliminary Findings in Healthy Adults. *PLOS ONE*, *7*(1), e30148.
https://doi.org/10.1371/JOURNAL.PONE.0030148

van Marle, H. J. F., Hermans, E. J., Qin, S., & Fernández, G. (2009). From Specificity to
Sensitivity: How Acute Stress Affects Amygdala Processing of Biologically Salient Stimuli.
Biological Psychiatry, *66*(7), 649–655. https://doi.org/10.1016/J.BIOPSYCH.2009.05.014

Walhovd, K. B., Fjell, A. M., Giedd, J., Dale, A. M., & Brown, T. T. (2017). Through Thick and
Thin: a Need to Reconcile Contradictory Results on Trajectories in Human Cortical
Development. *Cerebral Cortex*, *27*(2), 1–10. https://doi.org/10.1093/CERCOR/BHV301

Wang, H.-Y., Zhang, X.-X., Si, C.-P., Xu, Y., Liu, Q., Bian, H.-T., Zhang, B.-W., Li, X.-L., &
Yan, Z.-R. (2018). Prefrontoparietal dysfunction during emotion regulation in anxiety
disorder: a meta-analysis of functional magnetic resonance imaging studies.
Neuropsychiatric Disease and Treatment, *Volume 14*, 1183–1198.
https://doi.org/10.2147/NDT.S165677

Wang, S., Zhao, Y., Wang, · Xiuli, Yang, X., Cheng, B., Nanfang Pan, ·, Suo, X., & Gong, Q.
(2021). *Emotional intelligence mediates the association between middle temporal gyrus
gray matter volume and social anxiety in late adolescence*. *30*, 1857–1869.
https://doi.org/10.1007/s00787-020-01651-z

Wang, X., Cheng, B., Luo, Q., Qiu, L., & Wang, S. (2018). Gray matter structural alterations in
social anxiety disorder: A voxel-based meta-analysis. In *Frontiers in Psychiatry* (Vol. 9,
Issue SEP, p. 449). Frontiers Media S.A. https://doi.org/10.3389/fpsyt.2018.00449

Warner, V., Weissman, M. M., Mufson, L., & Wickramaratne, P. J. (1999). Grandparents,
Parents, and Grandchildren at High Risk for Depression: A Three-Generation Study.

Journal of the American Academy of Child & Adolescent Psychiatry, *38*(3), 289–296.

https://doi.org/10.1097/00004583-199903000-00016

Waugh, C. E., Lemus, M. G., & Gotlib, I. H. (2014). The role of the medial frontal cortex in the

maintenance of emotional states. *Social Cognitive and Affective Neuroscience*, *9*(12), 2001–

2009. https://doi.org/10.1093/SCAN/NSU011

Waylen, A., & Stewart-Brown, S. (2010). Factors influencing parenting in early childhood: a

prospective longitudinal study focusing on change. *Child: Care, Health and Development*,

36(2), 198–207. https://doi.org/10.1111/j.1365-2214.2009.01037.x

Weissman, M. M., Gammon, D. G., John, K., Merikangas, K. R., Warner, V., Prusoff, B. A., &

Sholomskas, D. (1987). Children of depressed parents [12]. *British Journal of General*

Practice, *44*(847), 853.

Weissman, M. M., Warner, V., Wickramaratne, P., Moreau, D., & Olfson, M. (1997). Offspring

of Depressed Parents 10 Years. *Arch Gen Psychiatry*, *54*, 932–940.

Weissman, M. M., Wickramaratne, P., Gameroff, M. J., Warner, V., Pilowsky, D., Kohad, R. G.,

Verdeli, H., Skipper, J., & Talati, A. (2016). Offspring of depressed parents: 30 years later.

American Journal of Psychiatry, *173*(10), 1024–1032.

https://doi.org/10.1176/appi.ajp.2016.15101327

Wen, D. J., Poh, J. S., Ni, S. N., Chong, Y. S., Chen, H., Kwek, K., Shek, L. P., Gluckman, P.

D., Fortier, M. V., Meaney, M. J., & Qiu, A. (2017). Influences of prenatal and postnatal

maternal depression on amygdala volume and microstructure in young children.

Translational Psychiatry, *7*(4), e1103–e1103. https://doi.org/10.1038/tp.2017.74

Zhang, X., Yao, S., Zhu, X., Wang, X., Zhu, X., & Zhong, M. (2012). Gray matter volume

abnormalities in individuals with cognitive vulnerability to depression: A voxel-based

morphometry study. *Journal of Affective Disorders*, *136*(3), 443–452. https://doi.org/10.1016/J.JAD.2011.11.005

Zhao, Y., Chen, L., Zhang, W., Xiao, Y., Shah, C., Zhu, H., Yuan, M., Sun, H., Yue, Q., Jia, Z., Zhang, W., Kuang, W., Gong, Q., & Lui, S. (2017). Gray Matter Abnormalities in Non-comorbid Medication-naive Patients with Major Depressive Disorder or Social Anxiety Disorder. *EBioMedicine*, 228–235. https://doi.org/10.1016/j.ebiom.2017.06.013

Zhu, Y., Gao, H., Tong, L., Li, Z., Wang, L., Zhang, C., Yang, Q., & Yan, B. (2019). Emotion Regulation of Hippocampus Using Real-Time fMRI Neurofeedback in Healthy Human. *Frontiers in Human Neuroscience*, *13*. https://doi.org/10.3389/fnhum.2019.00242

Zou, R., Tiemeier, H., Van Der Ende, J., Verhulst, F. C., Muetzel, R. L., White, T., Hillegers, M., & El Marroun, H. (2019). Exposure to maternal depressive symptoms in fetal life or childhood and offspring brain development: A population-based imaging study. *American Journal of Psychiatry*, *176*(9), 702–710. https://doi.org/10.1176/appi.ajp.2019.18080970